30STON KPro *news* SEPTEMBER 2016 | NUMBER 12

Comparing Repeat Donor Corneal Transplantation to Boston Keratoprosthesis in Patients with Previous Graft Failure

Sumayya Ahmad, MD, and Esen Akpek, MD

In 2013, when we became interested in the fate of repeat corneal transplantations, more than 46,000 corneal transplantations were performed in the United States. Repeat grafts accounted for the second most common indication for penetrating keratoplasty (PK), even though long-term outcomes are often poor. The Boston Type I keratoprosthesis (KPro) provides an alternative option to repeat PK. However, there are currently no guidelines to indicate which patients would be ideal candidates for a repeat PK versus a KPro. Despite the latest multi-center publications reporting favorable outcomes, there seems to be reluctance among

corneal surgeons to proceed with a KPro. Common practice is to perform multiple donor corneal transplantations in these patients until there is no reasonable expectation that the graft will remain clear. This likely translates into decreased likelihood of restored vision.

We performed a systematic review of published literature regarding repeat PK, as well as a review of a large multicenter cohort of patients who underwent KPro for previous graft failure to compare visual outcomes and complication rates.

Continued on page 3

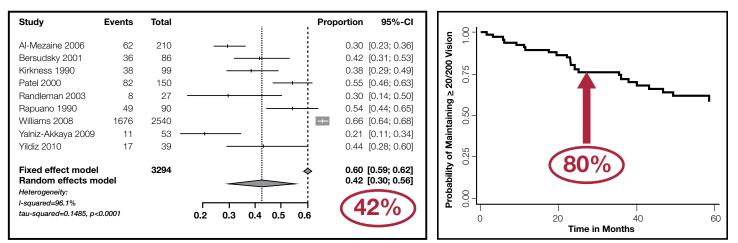

Penetrating Keratoplasty (PK)

Table and graph showing the random effects analysis evaluating the proportion of patients with repeat grafts who achieved 20/200 or better vision at 2 years. CI = confidence interval.

Type 1 Boston Keratoprosthesis (KPro)

Graph showing the probability of maintaining 20/200 or better vision with a Boston Type I KPro after graft failure at 2 years.

Ahmad S, Mathews PM, Lindsley K, Alkharashi M, Hwang FS, Ng SM, Aldave AJ, Akpek EK. Boston type 1 keratoprosthesis versus repeat donor keratoplasty for corneal graft Failure: A systematic review and meta-analysis. Ophthalmology. 2016 Jan;123(1):165-77.

> A Boston Keratoprosthesis update from Harvard Ophthalmology / Massachusetts Eye and Ear

> > DEPARTMENT OF



Massachusetts Ophthalmology Eye and Ear

Boston KPro *news*

In this issue:

Comparing Repeat Donor
Corneal Transplantation to
Boston Keratoprosthesis in
Patients with Previous Graft
Failure 1, 3
Integrated Micro-opto-mechanical
Pressure Sensor in the Boston
Keratoprosthesis 2
Total Conjunctival Flap in
KPro Surgery 4
Tissue Carriers for the Boston
Keratoprosthesis 5
Profiles of Boston
KPro Surgeons 6
The Boston KPro Team 8
Bibliography 10
Upcoming Events 15

The Boston KPro newsletter is published once annually.

Editor: Andrea Cruzat, MD

Co-Editors:

James Chodosh, MD, MPH Director, Boston KPro Clinical Programs

Claes Dohlman, MD, PhD Director, Boston KPro Research and Development

Larisa Gelfand Director, Boston KPro Business Operations

Integrated Micro-opto-mechanical Pressure Sensor in the Boston Keratoprosthesis

Eleftherios I. Paschalis, MSc, PhD; James Chodosh, MD, MPH; Claes H. Dohlman, MD, PhD

Although Boston KPro is the most successful keratoprosthesis to date, glaucoma remains a major complication, leading to vision loss in many patients. Unfortunately, standard tonometers cannot be used to measure intraocular pressure (IOP) in Boston KPro patients, and finger palpation is often inaccurate. Because delayed detection and treatment of elevated IOP can lead to irreversible optic nerve and retinal damage, there is a clear need for a reliable and accurate method to assess IOP in Boston KPro patients.

To address this problem, the KPro team developed a micro-opto-mechanical pressure system (MOMS) that is integrated in the optical stem of the Boston KPro device. The sensor provides contactless IOP measurements with very high accuracy. The MOMS is only 300 µm in diameter, and it is placed at the outer portion of the optical stem, thereby allowing unobstructed vision. Pressure measurements are performed using an external light detector that is connected to a fiber optic probe cable mounted on a slit lamp. We have tested the stability (drift) of the sensor in a dynamic environment for over one year, showing minimal pressure drift (<0.3 mmHg) across a range of pressures between -10 to +40 mmHg.

Boston Keratoprosthesis Fitted with MOMS Sensor



25/Feb/15 E. Paschalis

The first prototype devices for animal testing are now in development. This technology may be pivotal in the early detection and management of glaucoma, and we expect that it will help reduce vision loss in Boston KPro patients. Upon completion of a pre-clinical study in animals, the Boston KPro investigators at Mass. Eye and Ear will pursue a human pilot study.

2 BOSTON KPro *news*

Comparing Repeat Donor Corneal Transplantation to Boston Keratoprosthesis in Patients with Previous Graft Failure

Continued from page 1

We found that in the repeat PK group, there was a lower likelihood of maintaining a visual acuity of 20/200 or better at two years, compared with KPro implantation (42% vs. 80%). There was also a lower probability of maintaining a clear graft at five years after repeat PK (47%), compared to the probability of retaining the KPro (75%). Furthermore, the rate of progression of glaucoma was similar between repeat PK and KPro (25% vs. 30%, respectively). In general, in distinct contrast to common perceptions, the postoperative complication profiles were similar for both surgical procedures.

We found that underlying diagnoses, such as ocular surface disease, and the clinical setting, such as presence of glaucoma or a previous glaucoma surgery, had a profound impact on outcomes. Interestingly, the reports from developing countries had worse outcomes for the repeat PK analysis than the average we stated here, most likely secondary to poorer quality donor tissue and a sicker patient population. In contrast, tertiary care referral centers in developed countries reported somewhat encouraging results.

In 2013, only 624 KPros were implanted in the United States. In light of our results, we believe that the device may be underutilized because of misconceptions stemming from historical reports about the KPro. Although KPro surgery was once considered a last-resort procedure, its new design and better post-operative management have led to better outcomes. For older, well-educated and compliant patients with multiple graft failures, the KPro seems to be superior to repeat PK. By increasing awareness of our findings among cornea specialists, more patients may benefit from use of the KPro device.

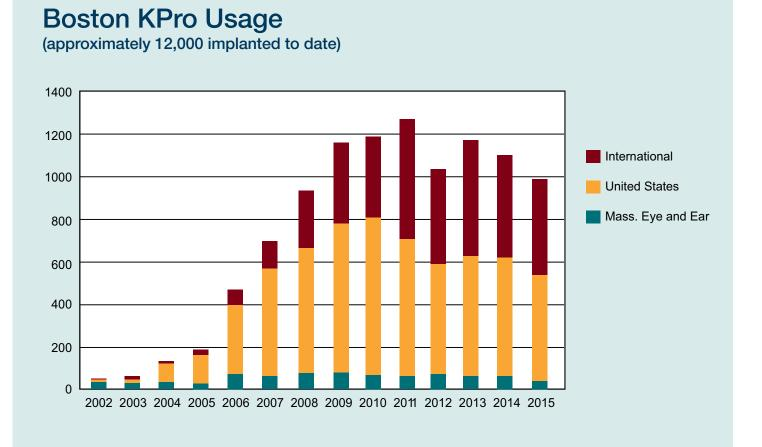

Total Conjunctival Flap in KPro Surgery

Claes H. Dohlman, Jamal Al-Merjan, and Nadia Sadeq

A conjunctival flap, covering the whole cornea and secured at the end of Boston KPro Type I surgery, is a valuable and underutilized safety measure in many clinical situations. In the past, varying techniques were used sporadically by mid-20th Century surgeons (DeVoe, Girard, Choyce, Strampelli, Bertelsen, Temprano, and others) for their devices. The potential was more systematically addressed in a study of 38 cases of Boston KPro Type I with a total conjunctival flap.¹ At that time, tissue melt around the polymethyl methacrylate (PMMA) KPro stem was very frequent because the back plate was solid without perforation and therefore, blocked access of nutrients from the aqueous to the carrier cornea keratocytes. The later addition of large holes in the back plate ameliorated much of the problem. However, even though graft melt is now much less common, it can still occur, especially in patients with autoimmune diseases and in very inflamed eyes. In these cases, a total conjunctival flap (Gundersen style) can have pronounced prophylactic value.

Conjunctival Flap Procedure: Important Technical Points

- After the 360° limbal peritomy, the flap should be mobilized as one piece from the temporal side of the bulb.
- The flap should be moderately thick and wide enough to fit loosely over the whole cornea.
- All epithelial cells on the corneal surface must be removed beforehand (e.g., by 70% ethanol) so that there is a complete apposition of two fresh connective tissue surfaces.
- The edges of the flap should be sutured (without tension) to the corneal limbus with four to six 10.0 nylon sutures.
- A small, central opening is then made in the flap. Alternatively the opening can be postponed for up to a few weeks.
- The small opening will then spontaneously widen until the whole front plate of the KPro is exposed.
- Ideally, the flap should then bulge out around the front plate edge of the device.

In such Boston KPro patients, the conjunctival flap will provide an intact epithelium that will prevent evaporative damage. It also protects the underlying stroma from inflammatory neutrophils in the tear film, which can release matrix metalloproteinases (collagenases, etc.) and cause tissue melt. Blood vessels will supply nutrients, and the α -2 macroglobulins in the blood may inhibit the destructive enzymes, thereby providing a second layer of defense against tissue melt. If the flap is thick, it builds up tissue around the KPro front plate and diminishes exposure damage.

Clinically, a conjunctival flap seems to have the same beneficial, protective effect as a soft contact lens when the latter is used around-the-clock (the flap serving as "poor man's contact lens"). It has the advantage of permanency, whereas a contact lens is expensive and can get lost. The downside is the extra time a conjunctival flap mobilization will take at the end of the KPro surgery—perhaps 15 minutes. Also, in severe disease states, the patient's conjunctiva may be so scarred or damaged that it cannot provide a flap.

Once a conjunctival flap is placed correctly and is well sutured without tension, the intact blood supply from above and below guarantees healing and permanence. (In contrast, a free flap of buccal mucosa, for instance, often fails over the KPro because there is a delay in establishing blood vessel connections.) Residual cosmetic problems are rare once the flap has healed, although veins in the flap area can occasionally remain somewhat dilated. (See pictures.)

Several conjunctival flap variations have later been suggested in repair of established melts.² Additionally, using thick conjunctiva with Tenon's capsule has been proposed for difficult pediatric cases.³

In summary, adding a conjunctival flap to standard Boston KPro Type I surgery extends surgery time but can be very protective in situations where tissue melt otherwise would be likely and where soft contact wear is impractical.

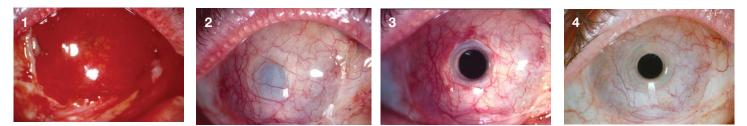

Total conjunctival flap in Boston KPro Type I. (Opening delayed.) 1. First postoperative day 2. One month later 3. Two days post central opening 4. Seven months later

1. Al-Merjan J, Sadeq N, Dohlman CH. Temporary tissue coverage of keratoprosthesis. Mid-East J Ophthalmol 2000; 8:12-18.

2. Eghrari AO, Ahmad S, Ramulu P, Iliff NT, Akpek EK. The usage of a conjunctival flap to improve retention of Boston Type I keratoprosthesis in severe ocular surface disease. Ocul Immunol Inflamm 2015; 23:1-6.

3. Aquavella. (Summer 2016.) Personal interview.

Tissue Carriers for the Boston Keratoprosthesis

Andrea Cruzat, MD, and Miguel González, MD, PhD

Although corneal allograft tissue for the Boston keratoprosthesis is readily available and affordable in developed countries with established eye banks, the global need vastly exceeds supply.

Human corneal tissue can be scarce and expensive in developing countries, which is why a simple, safe, and inexpensive alternative to corneal allografts is desirable. One option is to explore methods that increase viability time.¹ In 2008, the Eye Bank Association of America estimated that the United States harvested more than 92,000 corneas, of which 30,000 were unsuitable for optical grafting. However, about 25% of the unsuitable corneas could have been preserved.²

Several methods extend the time that a cornea can be stored—allowing the use of tissue that would otherwise be discarded. For instance, deep-frozen corneas have been shown to be as good as fresh tissue for the Boston KPro, but international shipping can be difficult.³ Gamma-irradiated human corneas, such as VisionGraft[®], have been used successfully as carriers for the Boston KPro, but costs remain high.^{4, 5} Glycerol-preserved corneas have been used for decades in lamellar surgery, and shipment is easy and practical.^{2, 6}

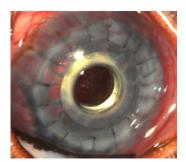

Descellularized porcine xenograft as a Boston KPro carrier in a Dutch-belted rabbit after 30 days of implantation.

In addition to preserving human tissue, various substitutes, such as autografts, xenografts, non-corneal autologous tissues, and laboratory-made constructs, may prove feasible as carrier tissue.¹

In countries with limited resources and no eye banks, the use of the patient's own cornea has obvious advantages, including low cost and easy logistics.⁷ While this approach is used in several countries, widespread adoption is limited by the health of the presurgical cornea. Sometimes the cornea is too damaged and thin, but many times a large conjunctival flap is extremely useful.⁸

In the future, laboratory-made tissue constructs may be an alternative carrier tissue.⁹ Researchers have successfully used carbodiimide crosslinked recombinant human collagen as lamellar grafts in humans.¹⁰ Synthetic tissue constructs would be low cost once mass produced and shipping would be easy. The challenge is making the constructs strong enough for full-thickness transplantations.

In addition to safety, KPro carrier tissue must also be low cost for the developing world. That is why corneal xenografts — particularly porcine corneas — are appealing. Porcine corneas are anatomically and physiologically similar to human corneas. They have comparable refractive power, size, and tensile strength, and they are readily available. As an example, porcine aortic valves and pericardia have successfully been used in humans for many decades.^{11,12} Recent genetic manipulation of pigs—in which the expression of specific antigens are reduced—is promising, but the costs remain high and availability is limited. We are currently studying inexpensive methods to sterilize and reduce xenograft antigenicity, hoping to make xenografts a real possibility as a KPro carrier for humans.^{13, 14}

- 5. Fadlallah A, Atallah M, Cherfan G, Awwad ST, Syed ZA, Melki SA. Gamma-irradiated corneas as carriers for the Boston type 1 keratoprosthesis: advantages and outcomes in a surgical mission setting. *Cornea* 2014;33(3):235-9.
- 6. Yang JW, Lin HC, Hsiao CH, Chen PY. Therapeutic penetrating keratoplasty in severe infective keratitis using glycerol-preserved donor corneas. Cornea 2012;31(1):1103-6.

7. Ament JD, Tilahun Y, Mudawi E, Pineda R. Role for ipsilateral autologous corneas as a carrier for the Boston keratoprosthesis: the Africa experience. Arch Ophthalmol 2010;128(6):795-7.

- 8. Eghrari AO, Ahmad S, Ramulu P, Iliff NT, Akpek EK. The Usage of a Conjunctival Flap to Improve Retention of Boston Type 1 Keratoprosthesis in Severe Ocular Surface Disease. Ocul Immunol Inflamm 2015;1-6.
- 9. Gonzalez-Andrades M, Garzon I, Gascon MI, et al. Sequential development of intercellular junctions in bioengineered human corneas. J Tissue Eng Regen Med 2009;3(6):442-9.
- 10. Fagerholm P, Lagali NS, Ong JA, et al. Stable corneal regeneration four years after implantation of a cell-free recombinant human collagen scaffold. *Biomaterials* 2014;35(8):2420-7.
- 11. Zhiqiang P, Cun S, Ying J, Ningli W, Li W. WZS-pig is a potential donor alternative in corneal xenotransplantation. Xenotransplantation 2007;14(6):603-11.
- 12. Hara H, Cooper DK. Xenotransplantation-the future of corneal transplantation? Cornea 2011;30:371-378.
- 13. Gonzalez-Andrades M, Carriel V, Rivera-Izquierdo M, et al. Effects of Detergent-Based Protocols on Decellularization of Corneas With Sclerocorneal Limbus. Evaluation of Regional Differences. *Transl Vis Sci Technol* 2015;4(2):13.
- 14. Gonzalez-Andrades M, de la Cruz Cardona J, Ionescu AM, Campos A, Del Mar Perez M, Alaminos M. Generation of bioengineered corneas with decellularized xenografts and human keratocytes. *Invest Ophthalmol Vis Sci* 2011;52(1):215-22.

^{1.} Cruzat A, Tauber A, Shukla A, Paschalis EI, Pineda R, Dohlman CH. Low-cost and readily available tissue carriers for the Boston keratoprosthesis: a review of possibilities. J Ophthalmol 2013;2013:686587.

^{2.} Feilmeier MR, Tabin GC, Williams L, Oliva M. The use of glycerol-preserved corneas in the developing world. *Middle East Afr J Ophthalmol* 2010;17(1):38-43.

^{3.} Robert MC, Biernacki K, Harissi-Dagher M. Boston keratoprosthesis type 1 surgery: use of frozen versus fresh corneal donor carriers. Cornea 2012;31(4):339-45.

^{4.} Akpek EK, Aldave AJ, Aquavella JV. The use of precut, gamma-irradiated corneal lenticules in Boston type 1 keratoprosthesis implantation. Am J Ophthalmol 2012;154(3):495-8 e491.

Profiles of Distinguished Boston KPro Surgeons

These distinguished surgeons were selected based on their exceptional contributions to Boston Keratoprosthesis (KPro) research, demonstrated excellence in clinical practice, and commitment to teaching the future leaders in the field.

Brandon D. Ayres, MD



Dr. Brandon Ayres has been part of the Cornea Service at the Wills Eye Hospital since 2005 and part of Ophthalmic Partners since 2007. He serves as an Assistant Surgeon at Wills Eye Hospital and an Instructor in Ophthalmology at Thomas Jefferson University.

Dr. Ayres earned his medical degree and completed residency training at the University of Medicine and Dentistry of New

Jersey. He subsequently completed a fellowship at Wills Eye Hospital.

Dr. Ayres specializes in all forms of corneal transplantation, including KPro, full thickness corneal transplants, Descemet's stripping endothelial keratoplasty (DSEK), Descemet's membrane endothelial keratoplasty (DMEK), and deep anterior lamellar keratoplasty (DALK). In fact, he was the first person at Wills Eye Hospital to perform DMEK. He has broad experience with KPro—as both a high-volume surgeon and mentor to colleagues and fellows. Additionally, Dr. Ayres treats all forms of infectious eye diseases and ocular surface disease (dry eye), and he performs all types of refractive and cataract surgery, including LASIK, phakic lens surgery for myopia, and multifocal intraocular lenses. He is also interested in repairing traumatic eye injuries and the anterior segment.

An active researcher, Dr. Ayres has conducted several studies on the Boston KPro procedure. In a recent study, he compared the effectiveness of sequential vs. concomitant glaucoma drainage implantation and KPro surgery. He found that while concomitant surgery had a similar incidence of failure, it also had significantly more favorable visual outcomes compared to sequential surgeries.

In addition to his clinical and scholarly achievements, Dr. Ayres also trains ophthalmology residents and fellows. During his first year as an Attending on the Cornea Service, he became the youngest recipient of the Golden Apple Award for best resident teacher at Wills Eye Hospital. He also lectures nationally and internationally at numerous academic conferences and is a member of the American Society of Cataract and Refractive Surgery's Complex Cataract Committee.

Shahzad I. Mian, MD



Dr. Mian is the Terry J. Bergstrom Collegiate Professor for Resident Education in Ophthalmology and Visual Sciences at the University of Michigan/Kellogg Eye Center. He also serves the Department as Associate Chair for Education and is a Professor of Ophthalmology and Visual Sciences.

Dr. Mian earned his medical degree from the Emory University School of Medicine

and completed residency training at Wills Eye Hospital of Thomas Jefferson University in Philadelphia. Later, he completed a Cornea, Refractive Surgery, and External Disease Fellowship at Massachusetts Eye and Ear.

A prominent KPro surgeon, Dr. Mian specializes in cornea and refractive surgery. His clinical areas of expertise include corneal transplantation, cataract surgery, IntraLase, custom cornea LASIK, LASEK, photorefractive keratectomy, corneal rings, conductive keratoplasty, ocular surface diseases, corneal infections, dystrophies and tumors, and dry eye disease.

Dr. Mian's research is focused on corneal transplantation techniques, ocular graft versus host disease, KPro, and eye banking. In 2007, he received the Anthony Adamis Award for Outstanding Research from the University of Michigan Kellogg Eye Center.

A mentor to medical students and residents, Dr. Mian is committed to training future generations on the use of KPro. He has been Director of the residency training program at the Kellogg Eye Center since 2004 and previously served as Fellowship Director in the department. In 2003 and 2012, he received the Bergstrom Faculty Teaching Award, which is presented by ophthalmology residents. In 2013, his leadership potential and excellence in teaching were recognized when he was selected to participate in the Michigan Education Scholars Program.

Additionally, Dr. Mian serves as the Vice Chair of the Residency Review Committee for Ophthalmology, Co-chair of the Accreditation Board for the Eye Bank Association of America, and Senior Medical Director of Eversight Michigan Eye Bank. He also serves on the Board of Directors for the Cornea Society, the Eye Bank Association of America, and the Program Director's Council of the Association of University Professors in Ophthalmology.

Günther Grabner, MD



Dr. Grabner is Chairman emeritus and Professor of Ophthalmology at the Eye Clinic of the Paracelsus Medical University in Salzburg, and the Medical University in Vienna, Austria.

Shortly after earning his medical degree at the University of Vienna Medical School, Dr. Grabner founded Austria's first Eye Bank at the Vienna Medical University in 1977. He went on

to complete a Corneal and Uveitis Fellowship at the Francis I. Proctor Foundation for Research in Ophthalmology at the University of California, San Francisco.

Dr. Grabner subsequently returned to Austria and established the cornea and uveitis units for the second Vienna Eye Clinic in 1983, the former clinic of Professor Ernst Fuchs. Two years later, he started an ambulatory center for refractive corneal surgery at the clinic.

Dr. Grabner has been performing keratoprosthesis surgery since 1994. He has also served on the steering committee for the KPro Study Group for the past 15 years. This group —comprised of KPro surgeons and researchers from around the world—fosters clinical and basic research on KPro.

Dr. Grabner's research focuses on KPro surgery, as well as corneal and intraocular presbyopia and astigmatism surgery, and glaucoma epidemiology. Notably, he developed a system to precisely asses near visual acuity (the Salzburg Reading Desk) and participated in the glaucoma epidemiology study (Salzburg Moorfields Collaborative Glaucoma Study). To date, he has published more than 250 articles in peer-reviewed journals, authored several book chapters, and received several awards, including the 2012 Barraquer Medal and Lecture of the International Society of Refractive Surgery and the 2014 Ridley Medal and Lecture of the European Society of Cataract & Refractive Surgeons.

Dr. Grabner is a member of the ESCRS, EuCornea, the ISRS/AAO, the DOG and the Austrian Ophthalmological Society. He has also served on the editorial boards of several leading peer-reviewed ophthalmic journals, including the Journal of Cataract and Refractive Surgery, Annals of Ophthalmology and Glaucoma, Klinische Monatsblätter für Augenheilkunde, Spektrum der Augenheilkunde, and Der Ophthalmologe.

Bilal Faiz Khan, MD



Dr. Khan established the United Medical and Dental College in Pakistan, where he is currently an Associate Professor of Ophthalmology and Dean of Academic Affairs.

Dr. Khan underwent medical training at the Aga Khan University in Pakistan. Following his residency training in ophthalmology, he completed a research fellowship in Keratoprosthesis (KPro) and a

Cornea, Refractive Surgery, and External Disease Fellowship at Mass. Eye and Ear, Harvard Medical School.

As a research fellow, Dr. Khan was involved in the design and manufacturing process of the Boston KPro, under the supervision of Claes H. Dohlman, MD, PhD, Director of Boston KPro Research and Development at Mass. Eye and Ear. Dr. Khan also collaborated with Dr. Marshall Doane, PhD, former Senior Scientist at Schepens Eye Research Institute of Mass. Eye and Ear, and John Graney at the J.G. Machine Shop.

Dr. Khan later returned to Pakistan and became the first cornea specialist to use the Boston KPro in Pakistan. He established a busy cornea clinic, where he currently sees patients from all over the country, as well as from South Asia and the Middle East. He has treated many patients with corneal graft failures, chemical burns, infections, and trauma. As one of the few cornea specialists in the country, his patient base includes more than 200 patients with Stevens-Johnson syndrome, many of whom would benefit from ocular surface rehabilitation. His keen interest in research has pushed him to try new treatment methodologies for severe corneal abnormalities.

Dr. Khan also established the Creek General Hospital, a 500-bed, free charity hospital in Karachi—the largest city in Pakistan. This hospital is a tertiary care institution with both undergraduate and postgraduate teaching programs.

In the future, Dr. Khan hopes to establish an ophthalmology residency program at the United Medical and Dental College, and he plans to investigate the effects of Boston Type II KPro in patients with auto-immune disorders.



Claes Dohlman, MD, PhD Translational Research



James Chodosh, MD, MPH Surgery, Translational Research



Roberto Pineda II, MD Surgery, Clinical Research



Samir Melki, MD, PhD Surgery, IOP Transducers



Joseph Ciolino, MD Surgery, Clinical Research



Andrea Cruzat, MD Clinical and Translational Research



Eleftherios Paschalis, MSc, PhD Bioengineering



Lucy Shen, MD Glaucoma



Reza Dana, MD, MSc, MPH Translational Research



Pablo Argüeso, PhD Enzymology, Glycobiology



Miguel Gonzalez, MD, PhD Clinical and Translational Research



Chengxin Zhou, PhD Translational Research



Dylan Lei, MD, PhD Translational Research



Vassiliki Kapoulea, MS KPro Research Assistant



Sarah Kim, MS KPro Research Assistant



Sandra Vizcarra KPro Laboratory Technician



Rhonda Walcott-Harris Administrative Assistant



Julie Stampfle KPro Customer Service Coordinator



Mary Lou Moar Consulting KPro Coordinator



Larisa Gelfand Director, Boston KPro Business Operations

2014

- In vivo performance of a drug-eluting contact lens to treat glaucoma for a month. Ciolino JB, Stefanescu CF, Ross AE, Salvador-Culla B, Cortez P, Ford EM, Wymbs KA, Sprague SL, Mascoop DR, Rudina SS, Trauger SA, Cade F, Kohane DS. *Biomaterials*. 2014;35(1):432-9.
- Anatomical survival and visual prognosis of Boston type I keratoprosthesis in challenging cases. de la Paz MF, Stoiber J, de Rezende Couto Nascimento V, de Toledo JA, Seyeddain O, Hitzi W, Grabner G, Barraquer RI, Michael R. *Graefes Arch Clin Exp Ophthlmol*. 2014;252:83-90.
- Very low risk of light-induced retinal damage during Boston keratoprosthesis surgery: a rabbit study. Salvador-Culla B, Behlau I, Sayegh RR, Stacy RC, Dohlman CH, Delori F. Cornea. 2014;33(2):184-90.
- Gamma-irradiated corneas as carriers for the Boston type I keratoprosthesis: advantages and outcomes in a surgical mission setting. Fadlallah A, Atallah M, Cherfan G, Awwad ST, Syed ZA, Melki SA. Cornea. 2014;33(3):235-9.
- 5. Boston keratoprosthesis type 1 device leak. Najem K, Sebag M, Harissi-Dagher M. *Can J Ophthalmol.* 2014,49(1):106-8.
- Glaucoma progression and role of glaucoma surgery in patients with Boston keratoprosthesis. Crnej A, Paschalis El, Salvador-Culla B, Tauber A, Drnovsek-Olup B, Shen LQ, Dohlman CH. *Cornea*. 2014;33(4):349-54.
- Alkali burn to the eye: protection using TNF-α inhibition. Cade F, Paschalis El, Regatieri CV, Vavvas D, Dana R, Dohlman CH. *Cornea*. 2014;33(4):382-9.
- Improving Boston type 1 keratoprosthesis procedure: one-touch femtosecond-assisted preparation and centration of donor carrier tissue. Malandrini A, Balestrazzi A, Canovetti A, Rossi F, Cortesini L, Lenzetti C, Pini R, Manabuoni L. *Eur J Ophthalmol.* 2014;24(2):191-5.
- An improved biofunction of titanium for keratoprosthesis by hydroxyapatite coating. Dong Y, Yang J, Wang L, Ma X, Huang Y, Qiu Z, Cui F. J Biomater Appl. 2014;28(7):990-7.
- Neutrophil collagenase, gelatinase B and myeloperoxidase in tears of Stevens-Johnson syndrome and mucous membrane pemphigoid patients. Arafat SN, Suelves AM, Spurr-Michaud S, Chodosh J, Foster CS, Dohlman CH, Gipson IK. *Ophthalmology*. 2014;121(1):79-87.
- 11. Reliable intraocular pressure measurement using automated radiowave telemetry. Paschalis E, Cade F, Melki S, Pasquale LR, Dohlman CH, Ciolino J. *Clin Ophthalmol.* 2014;8:177-85.
- 12. Successful Müller muscle-conjunctival resection in patients with Boston keratoprosthesis type I. Lim JM, Bang GM, Cortina MS, de la Cruz J, Setabur P. *Cornea*. 2014;33(3):240-2.
- Scleral intraocular pressure measurement in cadaver eyes preand post-keratoprosthesis implantation. Lin CC, Chen A, Jeng BH, Porco TC, Ou Y, Han Y. *Invest Ophthalmol Vis Sci.* 2014;55(4):2244-50.
- Glaucoma management in Boston keratoprosthesis type I recipients. Nguyen P, Chopra V. Curr Opin Ophthalmol. 2014;25(2):134-40.

- 15. **[The Boston keratoprosthesis.]** [Article in Chinese.] Wang L, Huang Y, Chodosh J, Dohlman CH. *Zhonghua Yan Ke Za Zhi*. 2014;50(4):307-2.
- 16. Dacryops in the setting of a Boston type II keratoprosthesis. Gonzalez-Saldivar G, Lee NG, Chodosh J, Freitag SK, Stacy RC. *Ophthal Plast Reconstr Surg.* 2014;30(3):e73-5.
- Technique of combined glaucoma tube shunt and keratoprosthesis implantation. Law SK, Huang JS, Nassiri N, Moghimi S, Nilforushan N, Parham A, Moossai J, Kim M, Caprioli J, Aldave AJ. *J Glaucoma*. 2014;23(8):501-7.
- Infectious endophthalmitis in Boston keratoprosthesis: Incidence and prevention. Behlau I, Martin KV, Martin JN, Naumova EN, Cadorette JJ, Sforza JT, Dohlman CH. *Acta Ophthalmol.* 2014;92(7):e546-55.
- Structural & functional rehabilitation in eyes with lamina resorption following MOOKP: Can the lamina be salvaged? lyer G, Srinivasan B, Agarwal S, Shanmugasundaram S, Rajan G. *Graefes Arch Clin Exp Ophthalmol.* 2014;252(5):781-90.
- A novel murine model for keratoprosthesis. Crnej A, Omoto M, Dohlman TH, Graney JM, Dohlman CH, Drnovsek-Olup B, Dana R. Invest Ophthalmol Vis Sci. 2014;55(6):3681-5.
- An innovative intrastromal keratoprosthesis surgery assisted by femtosecond laser. Alio JL, Abbouda A, Vega-Estrada A. Eur J Ophthalmol. 2014;24(4):490-3.
- Contact lens fitting and long-term management for the Boston keratoprosthesis. Nau AC, Drexler S, Dhaliwal DK, Mah F, Raju L, Deschler E. *Eye Contact Lens*. 2014;40(3):185-9.
- Use of intraocular video endoscopic examination in the preoperative evaluation of keratoprosthesis surgery to assess visual potential. Farias CC, Ozturk HE, Albini TA, Berrocal AM, Amescua G, Betancurt C, Parel JM, Oliveros MC, Gibbons A, Vargas JM, Perez VL. Am J Ophthalmol. 2014;158(1):80-6.
- Boston type 1 based keratoprosthesis (Auro KPro) and its modification (LVP KPro) in chronic Stevens Johnson syndrome. Basu S, Sureka S, Shukla R, Sangwan V. *BMJ Case Rep.* 2014;24;2014.
- UV crosslinking of donor corneas confers resistance to keratolysis. Arafat SN, Robert M-C, Shukla AN, Dohlman CH, Chodosh J, Ciolino JB. *Cornea*. 2014;33(9):955-9.
- Vision-related impact on quality of life in an elderly patient population after corneal transplantation. Puri S, Robinson SB, Wang J, Sikder S. Cornea. 2014;33(2):119-24.
- Influence of primary diagnosis and complications on visual outcome in patients receiving a Boston type 1 keratoprosthesis. De Rezende Couto Nascimento, de la Paz MF, Rosandic J, Stoiber J, Seyeddain O, Grabner G, Alvarez-Toledo J, Barraquer RI, Michael R. Ophthalmic Res. 2014;52(1):9-16.
- Outcomes following Boston type 1 keratoprosthesis implantation in aniridia patient at the University of Montreal. Hassanaly SI, Talajic JC, Harissi-Dagher M. Am J Ophthalmol. 2014;158(2):270-6.
- 29. Boston keratoprosthesis type I for herpes simplex and herpes zoster keratopathy. Brown CR, Wagoner MD, Welder JD, Cohen AW, Goins KM, Greiner MA, Kitzmann AS. *Cornea*. 2014;33(8):801-5.

- Experience with Boston keratoprosthesis type 1 in the developing world. De Oliveira LA, Pedreira Magalhães F, Hirai FE, Sousa LB. Can J Ophthalmol. 2014;49(4):351-7.
- UV cross-linking of donor corneas confers resistance to keratolysis. Arafat SN, Robert MC, Shukla AN, Dohlman CH, Chodosh J, Ciolino JB. *Cornea*. 2014;33(9):955-9.
- Long-term safety and efficacy of high-fluence collagen crosslinking of the vehicle cornea in Boston keratoprosthesis type 1. Kanellopoulos AJ, Asimellis G. Cornea. 2014;33(9):914-8.
- Boston type 1 keratoprosthesis for chemical and thermal injury. Phillips DL, Hager JL, Goins KM, Kitzmann AS, Greiner MA, Cohen AW, Welder JD, Wagoner MD. *Cornea*. 2014;33(9):905-9.
- Long-term outcomes of Boston type 1 keratoprosthesis implantation: A retrospective multicenter cohort. Srikumaran D, Munoz B, Aldave AJ, Aquavella JV, Hannush SB, Schultze R, Belin M, Akpek EK. Ophthalmology. 2014;121(11):2159-64.
- 35. Histopathological and immunohistochemical analysis of meltassociated retroprosthetic membranes in the Boston type 1 keratoprosthesis. Hou JH, Sivaraman KR, de la Cruz J, Lin AY, Cortina MS. *JAMA Ophthalmol.* 2014;132(9):1133-6.
- 36. A comparison of retrokeratoprosthetic membrane and conjunctival inflammatory responses to silicone oil. Gilbert AL, Jakobiec FA, Chodosh J, Eliott D. J Ophthalmic Inflamm Infect. 2014;26;4:15.
- Surgical cooperation during implantation of a Boston type-I keratoprosthesis. Tian B, Lu S, Zhang H, Wang F, Chen J, Zhai J, Su L. *Eye Sci.* 2014;29(4):233-6.
- Corneal inflammation after miniature keratoprosthesis implantation. Crnej A, Omoto M, Dohlman TH, Dohlman CH, Dana R. Invest Ophthalmol Vis Sci. 2014;16;56(1):185-9.
- New drug-eluting lenses to be applied as bandages after keratoprosthesis implantation. Carreira AS, Ferreira P, Ribeiro MP, Correia TR, Coutinho P, Correia IJ, Gil MH. Int J Pharm. 2014;477(1-2):218-26.
- Artificial corneas versus donor corneas for repeat corneal transplants. Akpek EK, Alkharashi M, Hwang FS, Ng SM, Lindsley K. Cochrane Database Syst Rev. 2014;11:CD009561.
- 41. A review of corneal melting after Boston keratoprosthesis. Robert MC, Dohlman CH. Semin Ophthalmol. 2014;29(5-6):349-57.
- 42. Vitreoretinal complications of the Boston keratoprosthesis. Modjtahedi BS, Eliott D. Semin Ophthalmol. 2014;29(5-6):338-48.
- 43. Collagen cross-linking of the Boston keratoprosthesis donor carrier to prevent corneal melting in high-risk patients. Robert MC, Arafat SN, Ciolino JB. Eye Contact Lens. 2014;40(6):376-81.
- 44. Medium-term outcomes of Boston type 1 keratoprosthesis implantation in Bangkok, Thailand. Lekhanont K, Thaweesit P, Muntham D, Chuckpaiwong V, Vongthongsri A. *Cornea*. 2014;33(12):1312-9.
- 45. Challenges in the implantation of a Boston type 1 keratoprosthesis and a glaucoma drainage device in a nanophthalmic eye. Senthil S, Turaga K, Kumar R, Sangwan VS. *BMJ Case Rep* 2014.

- Characteristics and management of patients with Boston type 1 keratoprosthesis explantation-the University of Montreal Hospital Center experience. Wang Q, Harissi-Dagher M. Am J Ophthalmol. 2014;158(6):1297-1304.e1.
- The role of intraocular video endoscopic fundal examination before keratoprosthesis surgery. Fukuda M, Liu C. Am J Ophthalmol. 2014;158(1):3-4.
- The Boston Keratoprosthesis 2014–a step in the evolution of artificial corneas. Dohlman CH, Cruzat A, White M. Spektrum der Augenheilkunde 2014;28:226-33.

2015

- Vision-related quality-of-life assessment using NEI VFQ-25 in patients after Boston keratoprosthesis implantation. Cortina MS, Hallak JA. Cornea. 2015;34(2):160-4.
- Primary implantation of type I Boston keratoprosthesis in nonautoimmune corneal diseases. Chang HY, Luo ZK, Chodosh J, Dohlman CH, Colby KA. *Cornea*. 2015;34(3):264-70.
- Predictors of visual outcomes following Boston type 1 keratoprosthesis implantation. Ahmad S, Akpek EK, Gehlbach PL, Dunlap K, Ramulu PY. *Am J Ophthalmol.* 2015;159(4):739-47.
- The Boston Keratoprosthesis type 1 as primary penetrating corneal procedure. Fadous R, Levallois-Gignac S, Vaillancourt L, Robert MC, Harissi-Dagher M. Br J Ophthalmol. 2015;99(12):1664-8.
- Idiopathic vitritis in the setting of Boston keratoprosthesis. Grassi CM, Crnej A, Paschalis El, Colby KA, Dohlman CH, Chodosh J. *Cornea*. 2015;34(2):165-70.
- 6. The Boston keratoprosthesis provides a wide depth of focus. Sayegh RR, Dohlman CH, Greenstein SH, Peli E. *Ophthalmic Physiol Opt.* 2015;35(1):39-44.
- Anterior segment optical coherence tomography in the longterm follow-up and detection of glaucoma in Boston type I keratoprosthesis. Qian CX, Hassanaly S, Harissi-Dagher M. Ophthalmology. 2015;122(2):317-25.
- Contact lens use in patients with Boston keratoprosthesis type 1: fitting, management, and complications. Thomas M, Shorter E, Joslin CE, McMahon TJ, Cortina MS. *Eye Contact Lens*. 2015;41(6):334-40.
- Boston type I keratoprosthesis of treatment of gelatinous droplike corneal dystrophy after repeated graft failure. Fadlallah A, Jakobiec FA, Mendoza PR, Zalloua PA, Melki SA. Semin Ophthalmol. 2015;30(2):150-3.
- Boston type I keratoprosthesis assisted with intraprosthetic amniotic membrane (AmniotiKPro sandwich technique). Navas A, Hernandez-Camarena JC, Serna-Ojeda JC, Ramirez-Miranda A, Graue-Hernández EO. Acta Ophthalmol. 2015;93(1):e87-8.
- Ultra high resolution optical coherence tomography in Boston type I keratoprosthesis. Zarei-Ghanavati S, Betancurt C, Mas AM, Wang J, Perez VL. J Ophthalmic Vis Res. 2015;10(1):26-32.

- Keratoprostheses for corneal blindness: A review of contemporary devices. Avadhanam VS, Smith HE, Liu C. *Clin Ophthalmol.* 2015;16(9):697-720.
- Boston keratoprosthesis: Outcomes and complications: A report by the American Academy of Ophthalmology. Lee WB, Shtein RM, Kaufman SC, Deng SX, Rosenblatt MI. *Ophthalmology*. 2015;122(7):1504-11.
- Re: Srikumaran et al.: Long-term outcomes of Boston type 1 keratoprosthesis implantation: a retrospective multicenter cohort (Ophthalmology 2014;121:2159-64). Sureka SP, Modi RR, Sahu SK. Ophthalmology. 2015;122(5):e31.
- Vitreoretinal aspects of permanent keratoprosthesis. Klufas MA, Yannuzzi NA, D'Amico DJ, Kiss S. Surv Ophthalmol. 2015;60(3):216-28.
- Schiotz tonometry accurately measures intraocular pressure in Boston type 1 keratoprosthesiseyes. Estrovich IE, Shen C, Chu Y, Downs JC, Gardiner S, Straiko M, Mansberger SL. *Cornea*. 2015;34(6):682-5.
- Bacteria colonizing the ocular surface in eyes with Boston type 1 keratoprosthesis: analysis of biofilm-forming capability and vancomycin tolerance. Jassim SH, Sivaraman KR, Jimenez JC, Jaboori AH, Federle MJ, de la Cruz J, Cortina MS. *Invest Ophthalmol Vis Sci.* 2015;56(8):4689-96.
- Long-term results of the Boston keratoprosthesis for unilateral corneal disease. Kosker M, Suri K, Rapuano CJ, Ayres BD, Nagra PK, Raber IM, Hammersmith KM. *Cornea*. 2015; 34(9):1057-62.
- Treatment of refractory keratitis after a Boston type I keratoprosthesis with corneal Collagen cross-linking. Zarei-Ghanavati S, Irandoost F. Cornea. 2015; 34(9):1161-3.
- Evaluation of the effect of N-acetylcysteine on protein deposition on contact lenses in patients with the Boston keratoprosthesis type I. Kruh JN, Kruh-Garcia NA, Foster CS. J Ocul Pharmacol Ther. 2015;31(6):314-22.
- Boston keratoprosthesis–clinical outcomes with wider geographic use and expanding indications–a systematic review. Al Arfaj K. Saudi J Ophthalmol. 2015;29(3):212-21.
- Ocular surface, fornix, and eyelid rehabilitation in Boston type I keratoprosthesis patients with mucous membrane disease. Rootman DB, Kim MJ, Aldave AJ, Douglas R, Hwang C, Goldberg R. Ophthal Plast Reconstr Surg. 2015;31(1):43-9.
- Correlation of serial scleral and corneal pneumatonometry. Kuo DS, Ou Y, Jeng BH, Bhisitkul R, Stewart JM, Duncan JL, Han Y. Ophthalmology. 2015;122(9):1771-6.
- Endophthalmitis in Boston keratoprosthesis: case series and review of literature. Chhablani J, Panchal B, Das T, Pathegay A, Motukupally SR, Pappuru RR, Basu S, Sangwan V. Int Ophthalmol. 2015;35(5):673-8.
- A brief review of Boston type-1 and osteo-odonto keratoprosthesis. Avadhanam VS, Liu CS. Br J Ophthalmol. 2015;99(7):878-87.
- Boston keratoprosthesis with severe ecstasia. Phelps PO, Warner EJ, Nehls SM. Ophthalmology. 2015;122(9):1736.
- 27. Intraocular radio-opaque ring. Shieh C, Folz E, Fekrat S. Ophthalmic Surg Lasers Imaging Retina. 2015;46(7):2-3.

- International outcomes of the Boston type I keratoprosthesis in Stevens-Johnson syndrome. Alexander JK, Basak SK, Padilla DB, Yu F, Aldave AJ. Cornea. 2015;34(11):1387-94.
- Periprosthetic tissue loss in patients with idiopathic vitreous inflammation after Boston keratoprosthesis. Grassi CM, Cruzat A, Taniguchi E, Crnej A, Colby KA, Dohlman CH, Chodosh J. Comea. 2015;34(11):1378-82.
- Boston type I keratoprosthesis for iridiocorneal endothelial syndromes. Phillips DL, Goins KM, Greiner MA, Alward WLM, Kwon YH, Wagoner MD. *Cornea*. 2015;34(11):1383-6.
- Epithelial downgrowth in the vitreous cavity and on the retina in enucleated specimens and in eyes with visual potential. Rachitskaya AV, Dubovy SR, Hussain RM, Perez VL, Alfonso EC, Berrocal AM. *Retina*. 2015;35(8):1688-95.
- 32. Successful acute and late management of a chemical burn with primary implantation of Boston type 1 keratoprosthesis. Ranjan A, Senthil S, Sangwan V. *BMJ Case Rep.* 2015;26.
- Incidence of Stevens-Johnson syndrome and chemical burns to the eye. White ML, Chodosh J, Jang J, Dohlman CH. *Cornea*. 2015;34(12):1527-33.
- Fungal infections after Boston type 1 keratoprosthesis implantation: Literature review and in vitro antifungal activity of hypochlorous acid. Odorcic S, Haas W, Gilmore MS, Dohlman CH. *Cornea*. 2015;34(12):1599-605.
- [Analysis of clinic results and complication associated with Boston keratoprosthesis.] [Article in Chinese.] Wang L, Bai H, Huang Y. *Zhonghua Yan Ke Za Zhi.* 2015;51(9):673-6.
- 36. Donor corneal transplantation vs Boston type 1 keratoprosthesis in patients with previous graft failures: A retrospective single center study (An American Ophthalmological Society thesis). Akpek EK, Cassard SD, Dunlap K, Hahn S, Ramulu PY. *Trans Am Ophthalmol Soc.* 2015;113:T31-T312.
- 37. Keratoprosthesis can be a viable option. Zloty P, John T, Shiuey Y. *Ophthalmology Management*. 2015;19(18-20,22-3,52).
- Boston type 1 keratoprosthesis for iridocorneal endothelial syndromes. Phillips DL, Goins KM, Greiner MA, Alward WL, Kwon YH, Wagoner MD. *Cornea*. 2015;34(11):1383-6.
- Retinal detachment after Boston keratoprosthesis: Incidence, predisposing factors and visual outcomes. Jardeleza MSR, Rheaume MA, Chodosh J, Lane AM, Dohlman CH. *Digit J Ophthalmol.* 2015;21(4):1-15.
- Improving Management and outcomes of the Boston type 1 keratoprosthesis: Lessons learned from available evidence. Boutin T, Jabbour S, Harissi-Dagher M. *Exp Rev Ophthalmol.* 2015;10:229-39.
- The usage of a conjunctival flap to improve retention of Boston Type I keratoprosthesis in severe ocular surface disease. Eghrari AO, Ahmad S, Ramulu P, Iliff NT, Akpek EK. Ocul Immunol Inflamm. 2015;23:1-6.
- 42. New technique of exposed glaucoma drainage tube repair: Report of a case. Berezina TL, Fechtner RD, Cohen A, Kim EE, Chu DS. J *Curr Glaucoma Pract.* 2015;9(2):62-4.

2016

- Scanning electron microscopic analysis of biofilm formation in explanted human Boston type I keratoprosthesis. Sivaraman KR, Hou JH, Chang JH, Behlau I, Cortina MS, de la Cruz J. Cornea. 2016;35(1):25-9.
- Large lamellar corneoscleral grafts: tectonic role in initial management of severe ocular chemical injuries. Iyer G, Srinivasan B, Rishi E, Rishi P, Agarwal S, Subramanian N. *Eu J Ophthalmol.* 2016;26(1):12-7.
- Delayed Boston keratoprosthesis exchange due to a preceding vitreoretinal surgery with intraoperative choroidal detachment. Relimpio López MI, Gessa Sorroche M, Garrido Hermosilla AM, Laborda Guirao T, Espejo Arjona F, Rodriguez de la Rua Franch E. Ophthalmologica. 2016;235(1):61.
- 4. Outcomes of repeat Boston type I keratoprosthesis implantation. Ahmad S, Matthews PS, Srikumaran D, Aldave AJ, Lenis T, Aquavella JV, Hannush SB, Belin M, Akpek EK. *Am J Ophthalmol.* 2016;161:181-7.
- Boston type I keratoprosthesis for failed keratoplasty. Hager JL, Phillips DL, Goins KM, Kitzmann AS, Grenier MA, Cohen AW, Welder JD, Wagoner MD. Int Ophthalmol. 2016; 36(1):73-8.
- Boston type 1 keratoprosthesis for primary congenital glaucoma. Haugsdal JM, Goins KM, Greiner MA, Kwon YH, Alward WLM, Wagoner MD. *Br J Ophthalmol.* 2016;100(3):328-31.
- Vitreoretinal complications in eyes with Boston keratoprosthesis type I. Rishi P, Rishi E, Koundanya VV, Mathur G, Iyer G, Srinivasan B. *Retina*. 2016;36(3):603-10.
- Protective effect of soft contact lenses after Boston keratoprosthesis. Kammerdiener LL, Speiser JL, Aquavella JV, Harissi-Dagher M, Dohlman CH, Chodosh J, Ciolino JB. Br J Ophthalmol. 2016;100(4):549-52.
- 9. Boston type 1 keratoprosthesis versus repeat donor keratoplasty for corneal graft failure: A systematic review and meta-analysis. Ahmad S, Mathews PM, Lindsley K, Alkharashi M, Hwang FS, Ng SM, Aldave AJ, Akpek EK. *Ophthalmology*. 2016;123(1):165-77.
- 10. Visual acuity outcomes of the Boston keratoprosthesis type 1: Multicenter study results. Rudnisky CJ, Belin MW, Guo R, Ciolino JB. *Am J Ophthalmol.* 2016;162:89-98.
- Suggested guidelines for reporting keratoprosthesis results: Consensus opinion of the Cornea Society, Asia Cornea Society, EuCornea, PanCornea, and the KPro Study Group. Belin MW, Güell JL, Grabner G. *Cornea*. 2016;35(2):143-4.
- Cornea reinnervation and sensation recovery in patients with herpes zoster ophthalmicus: An *in vivo* and *ex vivo* study of corneal nerves. Cruzat A, Hamrah P, Cavalcanti BM, Zheng L, Colby K, Pavan-Langston D. *Cornea*. 2016;35(5):619-25.
- Microbial keratitis and endophthalmitis after the Boston type 1 keratoprosthesis. Wagoner MD, Welder JD, Goins KM, Greiner MA. *Cornea.* 2016;35(4):486-93.
- 14. The role of titanium surface microtopography on adhesion, proliferation, transformation, and matrix deposition of corneal cells. Zhou C, Lei F, Chodosh J, Paschalis El. *Invest Ophthalmol Vis Sci.* 2016;57(4):1927-38.

- Type 1 Boston keratoprosthesis: Outcomes at two Canadian centres. Noel CW, Isenberg J, Goldich Y, Conlon R, Teichman J, Rubinger DA, Weinberg TA, Slomovic J, Chan CC, Rootman DS, Baig KM, Slomovic AR. *Can J Ophthalmol.* 2016;51(2):76-82.
- Boston type 1 keratoprosthesis from patient selection through postoperative management: A review for the keratoprosthetic surgeon. Williamson SL, Cortina MS. *Clin Ophthalmol.* 2016;10:437-43.
- Infliximab after Boston keratoprosthesis in Stevens Johnson syndrome. An update. Robert MC, Crnej A, Shen L, Papaliodis GN, Dana R, Foster CS, Chodosh J, Dohlman CH. *Ocul Immunol Inflamm.* 2016;25:1-5.
- Fungal infections in Boston keratoprosthesis patients: Lessons learned and novel developments on the horizon. Odorcic S, Sabeti S, Haas W, Durand ML, Dohlman CH. Semin Ophthalmol. 2016;31(1-2):71-84.
- Errata: Advantages of microscope-integrated intraoperative online optical coherence tomography: Usage in Boston keratoprosthesis type I surgery. Siebelmann S, Steven P, Hos D, Hüttmann G, Lankenau E, Bachmann B, Cursiefena C. J Biomed Opt. 2016;21(2):29801.
- Subconjunctival bevacizumab for the treatment of keratoprosthesis-associated cystoid macular edema. Muakkassa NW, Klein KA, Hamrah P, Reichel E. *Ophthalmic Surg Lasers Imaging Retina*. 2016;47(3):276-9.
- A drug delivery system for administration of anti-TNF-α antibody. Robert MC, Frenette m, Zhou C, Yan Y, Chodosh J, Jakobiec FA, Stagner AM, Vavvas D, Dohlman CH, Paschalis EI. *Transl Vis Sci Technol.* 2016;5(2):11.
- 22. Keratoprosthesis in pediatric keratitis-icthyosiform-deafness syndrome. Brown C, Rowlands M, Lee D, Geffin JA, Huang J. *J AAPOS*. 2016;20(1):73-5.
- 23. Glaucoma management after corneal transplantation surgeries. Kornmann HL, Gedde SJ. *Curr Opin Ophthalmol.* 2016;27(2):132-9.
- Visual and anatomical outcomes after Boston keratoprosthesis type 1 in chemical burn patients. Salvador-Culla B, Kolovou PE, Arzeno L, Martinez S, López MA. Cornea. 2016;35:911-6.
- 25. Ultra-widefield imaging of posterior segment pathology in the setting of the Boston keratoprosthesis. Kornberg DL, Yannuzzi NA, Klufas MA, D'Amico DJ, Orlin A, Kiss S. *Retina*. 2016;36(6):1101-10.
- Tear matrix metalloproteinases and myeloperoxidase levels in patients with Boston keratoprosthesis type I. Robert MC, Arafat SN, Spurr-Michaud S, Chodosh J, Dohlman CH, Gipson I. Cornea. 2016; 35(7):1008-14.
- In situ corneal cross-linking for recurrent corneal melting after Boston type 1 keratoprosthesis. Tóth G, Bucher F, Siebelmann S, Bachmann B, Hermann M, Szentmary N, Nagy ZZ, Cursiefen C. *Cornea*. 2016;35(6):884-7.
- 28. Infections after keratoprosthesis. Davies E, Chodosh J. Curr Opin *Ophthalmol.* 2016;27(4):373-7.
- Keratoprosthesis in Ectodermal Dysplasia. Wozniak RAF, Gonzalez M, Aquavella JV. Cornea. 2016;35(7):1026-8.

- Effect of penetrating keratoplasty and keratoprosthesis implantation on the posterior segment of the eye. An animal study. Crnej A, Omoto M, Dohlman TH, Gonzalez-Andrades M, Paschalis El, Cruzat A, Vu TH, Doorenbos M, Chen DF, Dohlman CH, Dana R. *Invest Ophthalmol Vis Sci.* 2016:57(4):1643-8.
- Titanium coating of the Boston keratoprosthesis. Salvador-Culla B, Jeong KJ, Kolovou PE, Chiang HH, Chodosh J, Dohlman CH, Kohane DS. Transl Vis Sci Technol. 2016;5(2):17. eCollection 2016.
- 32. Boston keratoprosthesis outcomes in severe ocular chemical burns in Southern China: A retrospective study. Gu J, Zhai J, Zhou S, Chen J. Adv Ther. 2016;33(5):760-73.
- Boston type 1 keratoprosthesis for gelatinous drop-like corneal dystrophy. Lekhanont K, Jongkhajornpong P, Chuephanich P, Inatomi T, Kinoshita S. *Optom Vis Sci.* 2016;93(6):640-6.
- 34. Injection after keratoprosthesis. Davies E, Chodosh J. Curr Opin Ophthalmol. 2016;27(4):373-7.
- 35. The utility of diaton tonometer measurements in patients with ocular hypertension, glaucoma, and glaucoma tube shunts: a preliminary study for its potential use in keratoprosthesis patients. Risma JM, Tehrani S, Wang K, Fingert JH, Alward WL, Kwon YH. *J Glaucoma*. 2016;25(8):643-7.
- Boston keratoprosthesis type I in the elderly. Homayounfar G, Grassi CM, Al-Moujahed A, Colby K, Dohlman CH, Chodosh J. Br J Ophthalmol. 2016 Jul 5. pii: bjophthalmol-2015-307868.
- Establishment of a novel in vitro model of stratified epithelial wound healing with barrier function. Gonzalez MA, Pastor LA, Mauris J, Cruzat A, Dohlman CH, Argüeso P. Sci Rep. 2016;6:19395.
- Long-term visual acuity, retention and complications observed with the type-I and type-II Boston keratoprosthesis in an Irish population. Duignan ES, Ni Dhubhghaill S, Malone C, Power W. Br J Ophthalmol. 2016;100(8):1093-7.
- Device-related endophthalmitis. Durand ML, Dohlman CH. In: Durand ML, Miller JW, Young LHY (eds). Endophthalmitis. Springer, Chennai 2016.
- 40. Sequential versus concomitant surgery of glaucoma drainage implant and Boston keratoprosthesis type 1. Patel V, Moster MR, Kishfy L, Barkan J, Zhan T, Raber IM, Ayres BD, Pro MJ, Waisbourd M. *Eur J Ophthalmol.* 2016 Apr. [Epub ahead of print]
- Corneal graft dellen in a patient implanted with a Boston keratoprosthesis type 1. Scotto R, Vagge A, Traverso CE. Int Ophthalmol. 2016 Apr 11. [Epub ahead of print]
- [Boston-keratoprosthesis: Preliminary experiences in 13 high-risk eyes from the department of ophthalmology of the University of Cologne.] [Article in German.] Schaub F, Hos D, Bucher F, Siebelmann S, Bachmann BO, Cursiefen C. *Ophthalmologe*. 2016;113(6):492-9.
- 43. Acute and chronic ophthalmic involvement in Stevens-Johnson syndrome/toxic epidermal necrolysis–a comprehensive review and guide to therapy. II. Ophthalmic Disease. Kohanim S, Palioura S, Saeed HN, Akpek EK, Amescua G, Basu S, Blomquist PH, Bouchard CS, Dart JK, Gai X, Gomes JA, Gregory DG, Iyer G, Jacobs DS, Johnson AJ, Kinoshita S, Mantagos IS, Mehta JS, Perez VL, Pflugfelder SC, Sangwan VS, Sippel KC, Sotozono C, Srinivasan B, Tan DT, Tandon R, Tseng SC, Ueta M, Chodosh J. Ocul Surf. 2016;14(2):168-88.

- 44. Stevens-Johnson syndrome: The role of an ophthalmologist. Jain R, Sharma N, Basu S, Iyer G, Ueta M, Sotozono C, Kannabiran C, Rathi VM, Gupta N, Kinoshita S, Gomes JA, Chodosh J, Sangwan VS. *Surv Ophthalmol.* 2016;61(4):369-99.
- Eyelid mass in Boston keratoprosthesis Type 2. Choi CJ, Stagner AM, Jakobiec FA, Chodosh J, Yoon MK. *Ophthal Plast Reconstr Surg.* 2016 May 9. [Epub ahead of print]
- Incidence, risk factors, and surgical management of Boston type 1 keratoprosthesis corneal melts, leaks, and extrusions. Chan CC, LoVerde L, Qiang J, Nordlund ML, Holland EJ. *Cornea*. 2016;35(8):1049-56.
- Boston Type 1 keratoprosthesis: Visual outcomes, device retention, and complications. Goins KM, Kitzmann AS, Greiner MA, Kwon YH, Alward WL, Ledolter J, Wagoner MD. *Cornea*. 2016 May 17. [Epub ahead of print]
- Keratoprosthesis: A review of recent advances in the field. Salvador-Culla B, Kolovou PE. J Funct Biomater. 2016;7(2):13.
- 49. Surgical management of bilateral limbal stem cell deficiency. Vazirani J, Mariappan I, Ramamurthy S, Fatima S, Basu S, Sangwan VS. *Ocul Surf.* 2016;14(3):350-64.
- An intractable case of prototheca keratitis and chronic endophthalmitis in Stevens-Johnson syndrome with Boston type 1 keratoprosthesis. Ng J, Minckler D, Walsh TJ, Farid M. Cornea. 2016 Jul 20. [Epub ahead of print]
- [Intraoperative optical coherence tomography in corneal and glaucoma surgical procedures.] [Article in German.] Siebelmann S, Bachmann B, Lappas A, Dietlein T, Hermann M, Roters S, Cursiefen C, Steven P. Ophthalmologe. 2016 Jul 19. [Epub ahead of print]
- 52. Outcomes after auro keratoprosthesis implantation: A low-cost design based on the Boston keratoprosthesis. Venugopal A, Rathi H, Rengappa R, Ravindran M, Raman R. *Cornea*. 2016 Jul 13. [Epub ahead of print]
- Long-term outcomes of the Boston type I keratoprosthesis in the management of corneal limbal stem cell deficiency. Aravena C, Bozkurt TK, Yu F, Aldave AJ. *Cornea*. 2016 Jul 6. [Epub ahead of print]
- 54. Re: Lee et al.: Boston keratoprosthesis: Outcomes and complications: A report by the American Academy of Ophthalmology (Ophthalmology 2015;122:1504-11). Kaufman AR, Colby KA. Ophthalmology. 2016 Jul;123(7):e42.
- 55. Comparison of swept-source and enhanced depth imaging spectral-domain optical coherence tomography in quantitative characterisation of the optic nerve head. Li D, Taniguchi EV, Cai S, Paschalis EI, Wang H, Miller JB, Turalba AV, Greenstein SH, Brauner S, Pasquale LR, Shen LQ. *Br J Ophthalmol.* 2016 Jun 13. [Epub ahead of print]
- 56. Boston keratoprosthesis for the treatment of corneal blindness: Clinical effectiveness and cost-effectiveness [Internet]. Ottawa (ON): Canadian Agency for Drugs and Technologies in Health; 2016 Apr 22.

Join Us at These Upcoming KPro Events



XXXIV Congress of the European Society of Cataract and Refractive Surgeons (ESCRS)

September 10-14, 2016: Copenhagen, Denmark

- Boston type 1 keratoprosthesis: From indications to innovations
 Prerequisite Course for Surgical Skills Training Course
 Saturday, September 10, 5–6 p.m.
 Leader: M. Soledad Cortina, MD
- Boston KPro Surgical Skills Training Course Sunday, September 11, 8:30–10:30 a.m. and 11 a.m.–1 p.m. Instructors: Alja Crnej, MD; Andrea Cruzat, MD

American Academy of Ophthalmology (AAO) Meeting

October 15-18, 2016: Chicago

- Boston Keratoprosthesis Users Breakfast
 Monday, October 17, 7–8:30 a.m.
 Hyatt Regency McCormick Place, Room CC10B/Jackson Park B
 If you plan to attend, e-mail: kpro_service@meei.harvard.edu
- AAO KPro Course
 The Boston Keratoprosthesis: Case-Based Presentations Highlighting the Essentials for Beginning and Experienced Surgeons.
 Sunday, October 16, 2–4:15 p.m.
 McCormick Place, Room N138
 Senior Instructor: Kathryn Colby, MD, PhD
 Instructors: Anthony J. Aldave, MD; Esen K. Akpek, MD; James V. Aquavella, MD; Mona
 Harissi-Dagher, MD; James Chodosh MD, MPH; Sadeer B Hannush, MD
- AAO KPro Course Glaucoma Management in Patients with Boston Keratoprosthesis Tuesday, October 18, 2–3 p.m. McCormick Place, Room N140 Senior Instructor: Lucy Q. Shen, MD Instructors: Simon K. Law, MD; Elise Vivan Taniguchi, MD; Angela V. Turalba, MD; Thasarat S. Vajaranant, MD
- AAO Boston Type I Keratoprosthesis Breakfast with the Experts

Monday, October 17, 7:30–8:30 a.m. McCormick Place, Hall A Senior Instructor: M Soledad Cortina, MD

 AAO Surgery for Severe Corneal Ocular Surface Disease LAB114A

Tuesday, October 18, 11 a.m.–1 p.m. McCormick Place, Room N227B Senior Instructor: Ali R. Djalilian, MD Recommended Lecture: LEC114 Surgery for Severe Corneal and Ocular Surface Disease Sunday, Oct 16, 10:15 a.m.–12:30 p.m. Room E351



E-mail your contact information to:

larisa_gelfand@meei.harvard.edu kpro_service@meei.harvard.edu

243 Charles Street, Boston, MA 02114

Boston KPro *e-news*

Please let us know if you would like to receive the e-mail version of Boston KPro news or if your mailing address has changed.

NAME:		
MAILING ADDRESS:		
E-MAIL ADDRESS:		
PHONE NUMBER:		
FAX NUMBER:		

Or send via fax to:

617-573-4369