

Newsletter of the NIDCD National Temporal Bone, Hearing and Balance Pathology Resource Registry

Inside

Scientific Article: Histopathology of the Stria Vascularis in Children......1

Laboratory Spotlight:

News: American Hearing Research Foundation Celebrates 50th Anniversary......7

Temporal Bone Donation Brochures: Order Brochures for your Office or Clinic....8

Research Article1
Laboratory Spotlight6
News and Announcements7

The REGISTRY is published semiannually by the NIDCD National Temporal Bone, Hearing and Balance Pathology Resource Registry. The Registry was established in 1992 by the National Institute on Deafness and Other Communication Disorders (NIDCD) of the National Institutes of Health to continue and expand upon the former National Temporal Bone Banks (NTBB) Program. The Registry promotes research on hearing and balance disorders and serves as a resource for the public and the scientific community about research on the pathology of the human auditory and vestibular systems.

HISTOPATHOLOGY OF THE STRIA VASCULARIS IN CHILDREN Collin S. Karmody M.D., F.R.C.S.E.¹

Edgar Bachor M.D., Ph.D.²

1 Department of Otolaryngology, Tufts University School of Medicine and the New England Medical Center Boston, Massachusetts, USA

2 Department of Otorhinolaryngology, SRH Zentralklinikum Suhl gGmbH, Germany

INTRODUCTION

Even the stria vascularis, presumably insidious, is regarded as a common cause of hearing loss in the elderly¹. This stimulated our interest as to whether or not there were similar changes in the stria vascularis of newborns, infants and children that might shed some light on the pathophysiology of hearing loss in childhood.

MATERIAL AND METHODS

We examined 120 temporal bones from 71 infants between the ages of newborn to ten years by light microscopy from the temporal bone collection at Tufts University School of Medicine and the New England Medical Center. This collection of temporal bones is unique in that the specimens were unselected, and are, therefore, representative of the broad spectrum of otopathology in the general population. They were collected as they became available at autopsy, and were not procured from patients with a personal or family history of otologic problems. The causes of death were many and varied. In the pediatric group, the largest segment died from infections. All temporal bones were fixed in 10% formalin, decalcified and processed in the usual manner by the celloidin technique.¹ The specimens were sectioned in the horizontal plane at a thickness of 20 μ m, every tenth section was stained with hematoxylin-eosin, and studied by light microscopy.

The stria was considered to be normal if all three layers (marginal, intermediate and basal) could be clearly identified and the cellular structure was normal at the light-microscopic level. Pathology of the stria vascularis was classified as

Histopathology of the Stria Vascularis in Children, Continued from page 1

(1) atrophy (2) widening (cystic change, infiltration or basophilic deposits) (3) anomlies (vascular or dysplasia) and (4) other (hyperpigmentation).

The stria was arbitrarily divided into three zones - upper, middle, and lower, according to the method of Zaytoun², the upper third being the area close to the insertion of Reissner's membrane and the lower third adjacent to the spiral prominence (Fig. 1). Autolytic changes were determined by comparing the preservation of the associated organ of Corti and supporting cells. If there were no significant changes in the organ of Corti, then small interstitial spaces were classified as edema. Severe disintegration of the organ of Corti and similar changes, especially of the marginal layer and elevation of the stria from the spiral ligament indicated autolysis. If the layers of the stria vascularis were loose with substrial spaces, this was classified as degeneration, the end stage of which was necrosis. Atrophy was defined as cellular loss and reduction in size and shape in one of the three zones. In addition, we looked for abnormal cells types in the different layers. Vascular anomalies were defined as the presence of vessels that were abnormal in size, shape or number. In the pediatric population, it is frequently difficult, if not impossible, to distinguish between dysplasia and atrophy of the stria. We believe that when there is obvious maldevelopment of the inner ear, an aberration of the stria should be considered as a dysplasia. On the

other hand, atrophy should be classified as a phenomenon that affects a normally developed organ.

RESULTS

The stria vascularis was normal in 75 (62.5%) specimens (Table 1). The next most frequent finding was atrophy in 31 ears (25.8%) (Fig. 2A). The most commonly affected area was the intermediate layer in the lower third (close to the spiral prominence). Narrowing was seen mainly in the upper third in older children, whereas in newborns, narrowing was primarily in the lower thirds – presumably a result of hypoplasia.

The stria vascularis was widened by cellular swelling, cellular hyperplasia or deposition of non-cellular material in 37 (30.8%), of which cyst formation was seen in 14 (11.6%) specimens (Fig. 2B). Macrocysts were large fluid-filled spaces in the marginal or intermediate layer.

Deposits of basophilic non-cellular material were found mainly between the intermediate and the basal cell layers in 13 (10.8%) of temporal bones (Fig. 2D). Six of these patients had renal disorders such as nephrosclerosis or Potter's syndrome. The other patients had died from non-renal problems. Infiltration with abnormal cells occurred in 10 (8.3%). In 3 children with leukemia, there was hemorrhage into the intermediate cell layer. In one patient with Niemann-Pick disease type A, the stria was loose and contained many plump cells with vacuolated cytoplasm which are typical of the disease.³

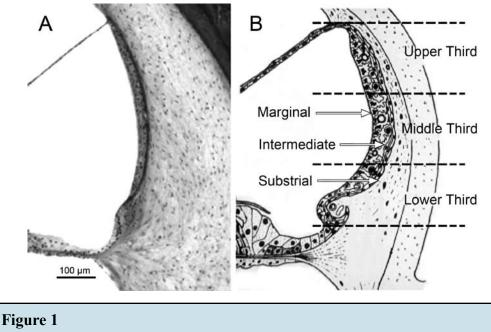

A. Normal stria vascularis of the basal turn in a newborn infant.

B. Schematic representation of location of strial pathology used in this study.

Anomalies of the stria vascularis were identified in 15 (12.5 %) specimens (Fig. 2C). Vascular anomalies were found in 9 (7.5%) (Fig. 2E). Some vessels could be traced from their origin to their destination in the spiral ligament without formation of an intermediate capillary bed.

DISCUSSION

The most frequent pathological picture seen in our study was atrophy, which seemed to be related to infections. Johnsson and Hawkins, however, by comparing the temporal bones of young and elderly patients, found a gradual loss of capillaries in the spiral ligament with aging⁴. They postulated that the stria was essential for the development of the organ of Corti and even suggested that strial dysfunction preceded degeneration of the organ of Corti. Also, Fujimura et al⁵ found deposition of IgG and thickening of strial vessels beginning as early as the first week of life in dominant white spotting W/Wv mice which are known to have hereditary sensorineural hearing loss.

Subotic at al⁶ described three types of changes of the stria vascularis in patients with documented

congenital hearing loss: pseudocyst formation with dark-stained deposits, accumulation of endothelial cells or irregularly shaped cells in the basal coil of the cochlea, and atrophy of the stria vascularis in all turns of the cochlea.

The gene KCNQ1, known to be a potassium channel regulator, is present in the stria vascularis. Rivas and Francis in a study of congenitally deaf KCNQ1 knockout mice found marked atrophy of the stria, contraction of the endolymphatic compartment, collapse and adhesion of Reissner's membrane and complete degeneration of the organ of Corti and the spiral ganglion⁷. They postulated that the histopathologic picture was comparable to that reported in humans with the Jervell and Lange-Nielsen syndrome. This study strongly suggests that the physiological integrity of the stria, possibly even in-utero, is essential for the physical development of the organ of Corti. Strial atrophy has been reported with many hearing problems, including presbycusis¹, viral infections, ototoxicity, noise exposure etc. With viral infections, we frequently saw atrophy or cyst formations in the stria vascularis with specific

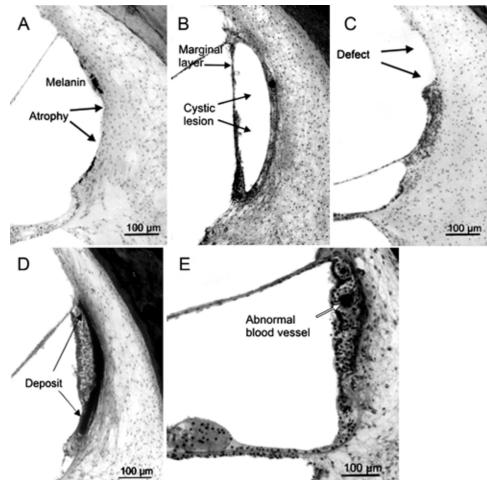

See Histopathology of the Stria Vascularis in Children, page 4

Figure 2

A. Atrophy of the stria in the middle third with accumulation of melanin in the upper and lower thirds.

B. Widening due to large cystic space in the intermediate layer of the stria.

C. Dysplasia of the upper third of the stria in a 3-day old girl.

D. Basophilic deposits between the intermediate and basal cell layer in a 18-month old boy with micropolygyria, hydrocephalus and glomerulosclerosis.

E. Vascular abnormality: there are several abnormal blood vessels in the intermediate cell layer of this 5-week girl with congenital microcephaly.

Histopathology of the Stria Vascularis in Children, Continued from page 3

the REGISTRY

DIRECTORS

Joseph B. Nadol, Jr., M.D. Saumil N. Merchant, M.D. Steven D. Rauch, M.D. Michael J. McKenna, M.D. Joe C. Adams, Ph.D. SCIENTIFIC ADVISORY COUNCIL Newton J. Coker, M.D. Howard W. Francis, M.D. Marlan R. Hansen, M.D. Raul Hinojosa, M.D. Herman A. Jenkins, M.D. Elizabeth M. Keithley, Ph.D. Robert I. Kohut, M.D. Fred H. Linthicum, Jr., M.D. Saumil N. Merchant, M.D. Joseph B. Nadol, Jr., M.D. Michael M. Paparella, M.D. Jai H. Ryu, M.D. Isamu Sando, M.D., D.M.Sc. P. Ashley Wackym, M.D. Charles G. Wright, Ph.D. COORDINATOR Julie Rose ADMINISTRATIVE STAFF Richard A. Cortese Tammi N. King Carol Y. Ota NEWSLETTER EDITORS General: Julie Rose Medical: Saumil N. Merchant, M.D. Joseph B. Nadol, Jr., M.D. NIDCD National Temporal Bone, Hearing and Balance Pathology **Resource Registry** Massachusetts Eye and Ear Infirmary 243 Charles Street Boston, MA 02114-3096 (800) 822-1327 Toll-free Voice

(617) 573-3711 Voice (888) 567-3277 Toll-free TTY (617) 573-3838 Fax e-mail: tbregistry@meei.harvard.edu Web: www.tbregistry.org

changes that seemed to be related to the type of virus⁸. A granulomatous-like stria was previously reported in mumps9 and measles10, while in-utero infections with the cytomegalovirus¹¹ or rubella virus¹² showed strial hyperplasia and/or cystic degeneration.

Although in this and other studies, the tendency is to focus on the more generalized changes affecting the whole cochlea, it must be remembered that local mechanisms have been shown experimentally to control local homeostasis of inner ear fluids^{13,14} which alters function of local receptors. Localized cystic and other lesions may be asymptomatic or present with mild hearing loss.

Another important group of strial changes was the presence of basophilic deposits. Currently, the biochemical composition and etiology of these deposits is unknown. Zaytoun² found basophilic deposits in 2% of temporal bones, which he related to patients with renal failure and suggested that immune complexes are a major source of these deposits. However, less than half of our group with basophilic deposits had renal disease, and infants with multiple anomalies had no more deposits than other groups.

In our cohort, widening of the stria vascularis was only a descriptive entity related to a variety of etiologies. Thickened strial vessels were found in one patient, but no detailed history was available. Similar thickening of the strial vessels have been described in patients with Type I diabetes¹⁵. Widening of the stria can also be caused by other phenomena such as infiltration with leukemic cells¹⁶, macrophages filled with lipids³, and hemorrhage due to leukemia¹⁷.

This study was confined to the stria vascularis. Although the stria impacts directly on the functioning of the inner ear, it also works in concert with the cells of the spiral ligament, Hensen's cells and hair cells to achieve normal functioning of the scala media. The histopathology of this structure, therefore, must be integrated with the status of the rest of the scala media. Our premise is that the (pathologic) changes and lesions of the stria vascularis that we documented, although not correlated with detailed hearing tests, could provide the basis for some degree of hearing losses.

Table 1Classification and frequency of histopathological findings in the human stria vascularisn=120 temporal bones from 71 patients. 20 temporal bones showed more than one abnormality			
Normal	75	62.5%	
Atrophy			
uniform	23	19.1%	
granulomas	8	6.7%	
Widening			
cystic changes	14	11.6%	
infiltration	10	8.3%	
deposits (basophil)	13	10.8%	
Anomalies			
vascular abnormalities	9	7.5%	
dysplasia	6	5.0%	
Other			
hyperpigmentation	19	10.7%	

The Registry, Vol. 14, No. 2, Summer 2006/2007

ACKNOWLEDGEMENTS

The authors would like to thank Julie A.Swan for her kind assistance in this study and Claudia Wacker, Medical photographer.

REFERENCES

1. Schuknecht HF, Watanuki T, Takahashi T, et al: Atrophy of the stria vascularis, a common cause for hearing loss. Laryngoscope 1974; 84:1777-1821.

2. Zaytoun GM: Basophilic deposits in the stria vascularis. A clinicopathological update. Ann.Otol.Rhinol.Laryngol. 1983; 92:242-248.

3. Bachor E, Karmody CS: A histopathological temporal bone study of type A Niemann-Pick disease. Eur.Arch.Otorhinolaryngol. 1992; 249:97-97.

4. Johnsson LG, Hawkins JE, Jr: Symposium on basic ear research. II. Strial atrophy in clinical and experimental deafness. Laryngo-scope 1972; 82:1105-1125.

5. Fujimura T, Suzuki H, Shimizu T, Tokui N, Kitamura T, Udaka T, Doi Y: Pathological alterations of strial capillaries in dominant white spotting W/Wv mice. Hear Res. 2005;209:53-9. Epub 2005 Jul 28.

6. Subotic R, Handzccuk J, Cuk V: Morphological changes of stria vascularis in congenital hearing impairment due to membranous labyrinth underdevelopment. Acta Otolaryngol.1997 Jul;117(4):513-7.

7. Rivas A, Francis HW: Inner ear abnormalities in a KCNQ1 (KVLQT1) knockout mouse: a model of Jervell and Lange-Nielsen syndrome. Otol Neurotol. 2005 May;26(3):415-24.

8. Karmody CS: Viral labyrinthitis: Early pathology in the human. Laryngoscope 1983; 93:1527-1533.

9. Linthicum FH, Jr., Davey PR, Ward PH: Inner ear pathology in deafness due to mumps. Ann.Otol.Rhinol.Laryngol. 1960; 69:618-635.

10. Linthicum FH, Jr., Hemenway WG: Inner ear pathology due to measles. Ann.Otol.Rhinol.Laryngol. 1954; 63:754-771.

11. Davis GL: Cytomegalovirus in the inner ear. Case report and electron microscopic study. Ann.Otol.Rhinol.Laryngol. 1969; 78:1179-1188.

12. Ward PH, Honrubia V, Moore BS: Inner ear pathology in deafness due to maternal rubella. Arch.Otolaryngol. 1968; 87:40-46.

13. Meyer zum Gottesberge AM, Gagelmann M, Forssmann WG: Atrial natriuretic peptide-like immunoreactive cells in the guinea pig inner ear. Hear.Res. 1991; 56:86-92.

14. Ohyama K, Salt AN, Thalmann R: Volume flow rate of perilymph in the guinea pig cochlea. Hear.Res. 1988; 35:119-130.

15. Fukushima H, Cureoglu S. Schachern PA, Kusunoki T, Oktay MF, Fukushima MM, Harada T: Cochlear changes in patients with type 1 diabetes mellitus. Otolaryngol Head Neck Surg 2005; Jul;133(1):100-6.16.

16. Tange RA: Three cases of vascular problems in the human stria vascularis. Acta Otolaryngol Suppl 1985;423:89-93.

17. Schuknecht HF, Igarashi M, Chasin WD: Inner Ear Hemorrhage in Leukemia. A Case Report. Laryngoscope 1965 Apr;75:662-8.

Address for correspondence: Collin S. Karmody, M.D. Department of Otolaryngology Tufts-New England Medical Center 750 Washington Street Boston, MA 02111 e-mail: ckarmody@tufts-nemc.org

Otopathology Mini-Travel Fellowship Program

The NIDCD National Temporal Bone Registry is pleased to announce the availability of mini-travel fellowships. The fellowships provide travel funds for research technicians and young investigators to visit a temporal bone laboratory for a brief educational visit, lasting approximately one week. *The emphasis is on the training of research assistants, technicians and junior faculty.* The fellowships are available to:

1) U.S. hospital departments who aspire to start a new temporal bone laboratory 2) Inactive U.S. temporal bone laboratories that wish to reactivate their collections or 3) Active U.S. temporal bone laboratories that wish to learn new research techniques

Two fellowship awards will be made each year (\$1,000 per fellowship). The funds may be used to defray travel and lodging expenses. Applications will be decided on merit.

Interested applicants should submit the following:

A 1-2 page outline of the educational or training aspect of the proposed fellowship 2) Applicant's curriculum vitae
Letter of support from applicant's temporal bone laboratory director or department chairman 4) Letter from the host temporal bone laboratory, indicating willingness to receive the traveling fellow

Applications should be sent to:

Saumil N. Merchant, M.D. NIDCD National Temporal Bone Registry Massachusetts Eye and Ear Infirmary 243 Charles Street Boston, MA 02114

5

LABORATORY SPOTLIGHT

Scientific study of the human temporal bone and related brain tissue is a time-consuming process performed in highly specialized otopathology laboratories by researchers who are dedicated to enhancing our understanding of the pathology underlying disorders of hearing and balance. "Laboratory Spotlight" is a continuing series of articles offering a glimpse inside the laboratories in the United States and abroad conducting temporal bone research.

Temporal Bone Collection Department of Otolaryngology Tufts University School of Medicine Tufts-New England Medical Center, Boston, Massachusetts, USA

The Temporal Bone Collection at the Department of Otolaryngology, Tufts University School of Medicine in Boston consists of over 200 human temporal bones. Of these, 120 bones are from children. The collection was started in 1970 by Dr. Collin Karmody, Professor of Otolaryngology at Tufts University School of Medicine. Most of the temporal bone specimens were processed using the standard celloidin technique, but a few were embedded in plastic.

This collection of temporal bones is unique in that the specimens were collected as they became available at autopsy; patients with a personal or family history of otologic disorders were not pre-selected. Therefore, the collection is representative of the broad spectrum of otopathology in the general population. The collection is also unique in that over half of the specimens are from children. In addition to human specimens, the collection also contains over 100 animal specimens, including tissue from squirrel monkeys, guinea pigs etc. as a result of various experiments performed over the years.

The laboratory stopped actively processing new specimens in 1994. It now serves as a repository of material collected and processed over the years. Dr. Collin Karmody continues his stewardship as custodian of the collection (see photo). The material continues to be in active use for scientific study, with ongoing collaborations with various faculty both within and outside the department of Otolaryngology. There has been a longstanding and particularly fruitful collaboration with Dr. Edgar Bachor, Chief of Otolaryngology at SRH Zentralklinikum Suhl gGmbH in Germany (see photo).



Collin S. Karmody M.D., F.R.C.S.E.



Edgar Bachor M.D., Ph.D.

Temporal Bone Laboratory, Continued from page 6

Scientific publications in otopathology from the Tufts-New England Medical Center collection:

1: Gruen PM, Carranza A, Karmody CS, Bachor E. Anomalies of the ear in the Pierre Robin triad. *Ann Otol Rhinol Laryngol.* 2005 Aug;114(8):605-13.

2: Bachor E, Just T, Wright CG, Pau HW, Karmody CS. Fixation of the stapes footplate in children: a clinical and temporal bone histopathologic study. *Otol Neurotol.* 2005 Sep;26(5):866-73.

3: Rother T, Schrock-Pauli C, Karmody CS, Bachor E. 3-D reconstruction of the vestibular endorgans in pediatric temporal bones. *Hear Res.* 2003 Nov;185(1-2):22-34.

4: Bachor E, Karmody CS. Ante mortem ruptures of the endolymphatic membranes in children: real finding or artifact? *ORL J Otorhinolaryngol Relat Spec*. 2002 Nov-Dec;64(6):390-6.

5: Bachor E, Wright CG, Karmody CS. The incidence and distribution of cupular deposits in the pediatric vestibular labyrinth. *Laryngoscope*. 2002 Jan;112(1):147-51.

6: Bachor E, Karmody CS. [Retraction of the endolymphatic membranes in temporal bones of the Wittmaack and Tufts collections] *Laryngorhinootologie*. 2001 Mar;80(3):132-40. German.

7: Bachor E, Selig YK, Jahnke K, Rettinger G, Karmody CS. Vascular variations of the inner ear. *Acta Otolaryngol.* 2001 Jan;121(1):35-41.

8: Bachor E, Karmody CS. Neural hearing loss in a child with poliomyelitis: a histopathological study. *J Laryngol Otol.* 2001 Mar;115(3):243-6.

9: Roede J., Bachor E. Ösophagus. In *Praxis der Hals-Nasen-Ohren-Heilkunde, Kopf- und Halschirurgie*. Hrsg Strutz J, Mann W. Thieme Stuttgart 2001; 544-552, 741-74.

10: Bachor E, Sudhoff H, Litschel R, Karmody CS. The pathology of the temporal bones of a child with acquired cytomegalovirus infection: studies by light microscopy, immunohistochemistry and polymerase-chain reaction. *Int J Pediatr Otorhinolaryngol.* 2000 Oct 16;55(3):215-24.

11: Bachor E, Byahatti S, Karmody CS. New aspects in the histopathology of the cochlear aqueduct in children. *Am J Otol.* 1999 Sep;20(5):612-20.

12: Karmody CS, Byahatti SV, Blevins N, Valtonen H, Northrop C. The origin of congenital cholesteatoma. *Am J Otol.* 1998 May;19(3):292-7. Review.

13: Bachor E, Knop E, Karmody CS, Northrop C, Carranza A, Schuknecht HF. Temporal bone histopathology of Niemann-Pick disease type A. *Am J Otolaryngol*. 1997 Sep-Oct;18(5):349-62. No abstract available.

14: Bachor E, Byahatti S, Karmody CS. The cochlear aqueduct in pediatric temporal bones. *Eur Arch Otorhinolaryngol*. 1997;254 Suppl 1:S34-8.

15: Bachor E, Karmody CS. Endolymphatic hydrops in children. *ORL J Otorhinolaryngol Relat Spec.* 1995 May-Jun;57(3):129-34.

16: Bachor E, Karmody CS. The utriculo-endolymphatic valve in pediatric temporal bones. *Eur Arch Otorhinolaryngol*. 1995;252(3):167-71.

17: Bachor E, Karmody CS. Hydrocephalus and the status of endolymphatic membranes in temporal bones of children: A histopathological study. In *Intracranial and intralabyrinthine fluids* - *basic aspects and clinical applications*. Eds Ernst A, Marchbanks R, Samii, M. Springer Verlag, Heidelberg. 1996; 93-103.

18: Bachor E, Karmody CS. Endolymphatic hydrops in temporal bones of children. An early sign of Meniere's disease in children? In: *Meniere's disease: Perspectives in the '90s.* Eds Filipo R, Barbara M. Kugler Amsterdam 1994; 131-132.

19: Bachor E., Karmody CS. The utriculo-endolymphatic valve and endolymphatic hydrops in children: a temporal bone histopathological study. In: *Meniere's disease: Perspectives in the '90s*. Eds Filipo R, Barbara M. Kugler Amsterdam 1994; 227-229.

20: Karmody CS. Viral labyrinthitis: early pathology in the human. *Laryngoscope*. 1983 Dec;93(12):1527-33.

American Hearing Research Foundation Celebrates 50th Anniversary

On November 8, 2006, the American Hearing Research Foundation (AHRF) celebrated its 50th anniversary with a gala reception and dinner at Northwestern Memorial Hospital.

During its 50 years of operation, the AHRF has helped educate the public about hearing and balance-related disorders, and has provided funding to university and university-affiliated hospitals to investigate causes, preventions and cures for hearing and balance disorders related to the inner ear. To date, the AHRF has supported 160 research projects throughout the United States and Canada, continues to fund eight to 12 research projects each year, with an average grant amount of \$20,000. The Foundation also gives three special grants: the Eugene L. Derlacki, M.D., Grant, a \$50,000 grant that spans two years, and the Georgia Birtman Grant, a \$75,000 annual grant with funding from the Georgia Birtman Fund, the AHRF and Northwestern Memorial Foundation, that goes to support otologic and neurotologic research, and the annual Wiley H. Harrison Grant of \$25,000 for research projects selected by the CORE Committee of the American Academy of Otolaryngology—Head & Neck Surgery.

Additionally, the AHRF provides information on hearing and balance disorders related to the inner ear through its website, which has more than 60 in-depth articles written and reviewed by expert physicians and researcher in these fields, and its newsletter, which is published three times per year and goes to more than 7,000 patients, physicians and friends of the Foundation, three times per year for no charge.

Learn more about the American Hearing Research Foundation at www.american-hearing.org

7



NON-PROFIT ORG U.S. POSTAGE PAID BOSTON, MA PERMIT NO. 53825

Address Service Requested

PLEASE! Notify us of your change of address before you move. Each undelivered newsletter is returned to the Registry office at a cost of \$.70. Our loss is over \$1.00 per unit. *Thank you!*

Free Brochures for your Office or Clinic about Temporal Bone Research and Donation

That Others May Hear is a short brochure which describes briefly the functions of the Registry, and answers commonly asked questions regarding the temporal bone donation process. (Dimensions: 9" x 4")

The Gift of Hearing and Balance: Learning about Temporal Bone Donation is a 16-page, full-color booklet which describes in more detail the benefits of temporal bone research. It also answers commonly asked questions regarding the temporal bone donation process. (Dimensions: 7" x 10")

If you are willing to display either or both of these brochures, please complete the form below and return it to the Registry by mail or fax. The brochures will be sent to you **free of charge**. Please circle the amount requested for each brochure or write in amount not listed.

That Others May Hear	_25 50 100	The Gift of Hearing and Balance 25 50 100
Enrollment Packets 25	5 50 100	Newsletters 25 50 100
NAME:		
ADDRESS:		
ADDRESS:		
CITY, STATE, ZIP:		
Registry, Massachu	ry at: NIDCD National T setts Eye and Ear Infirm	Cemporal Bone, Hearing and Balance Pathology Resource ary, 243 Charles Street, Boston, MA 02114 73-3838, Email: tbregistry@meei.harvard.edu