

Radiology and Histology, Vertical Sections

Otopathology Laboratory



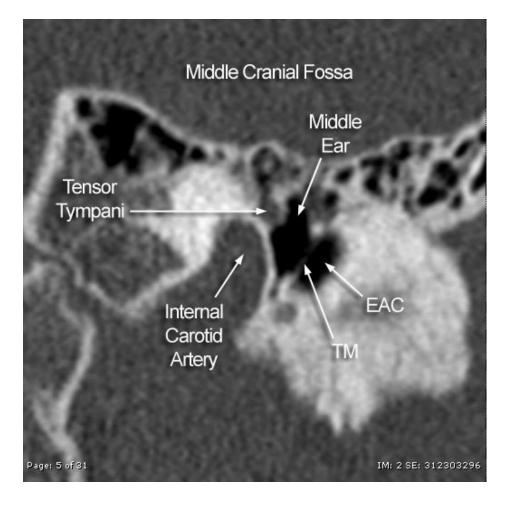

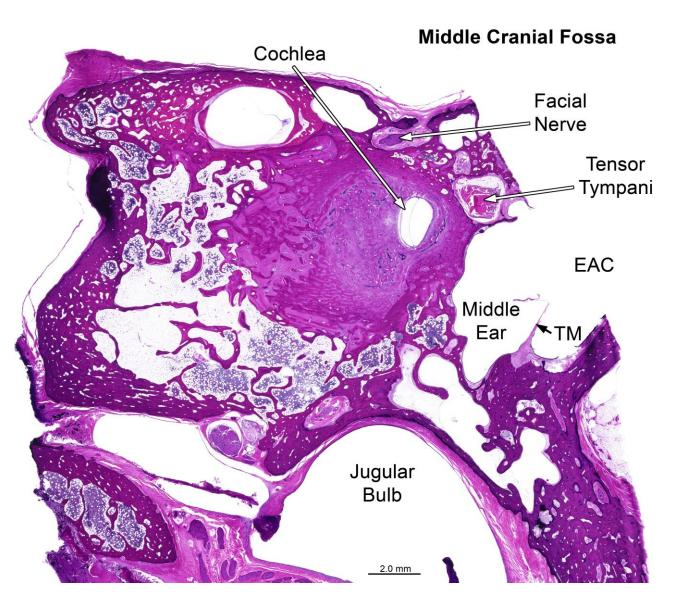

Middle Cranial Fossa

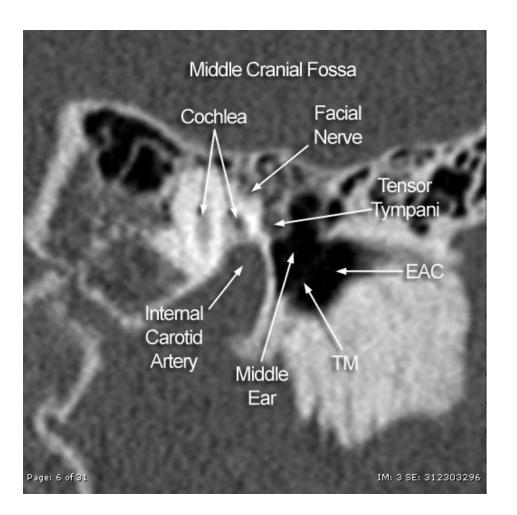

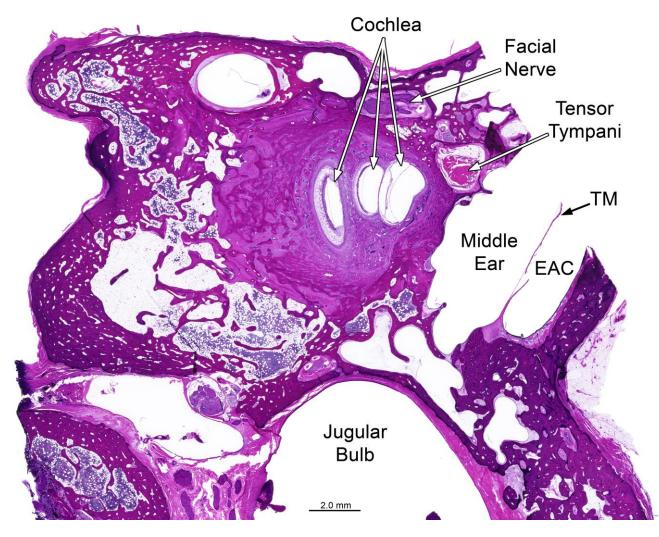

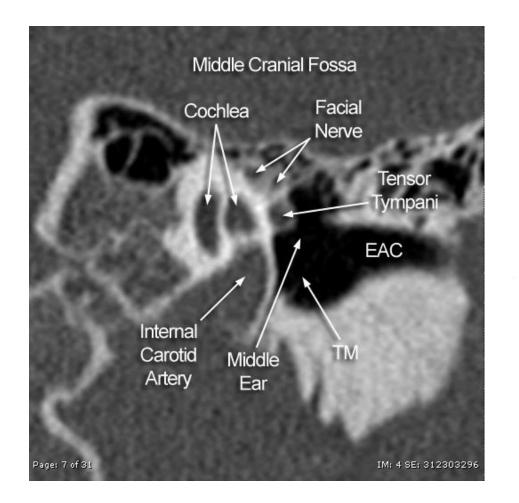

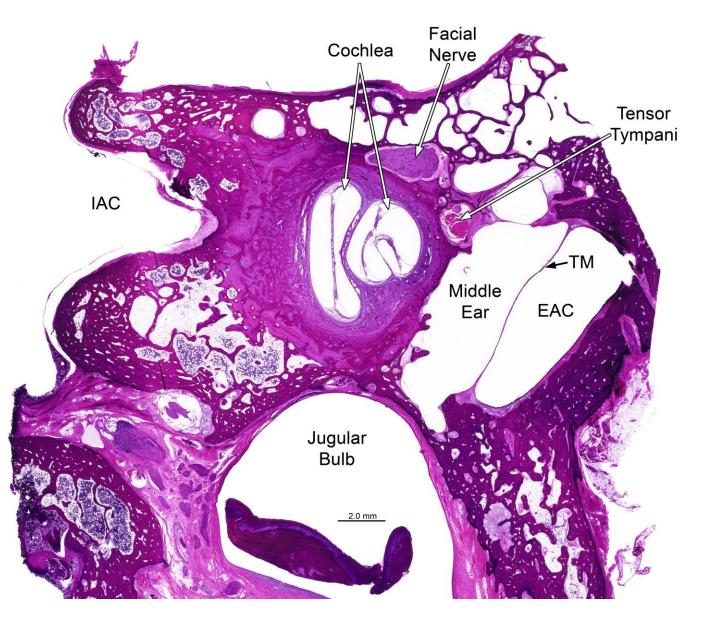

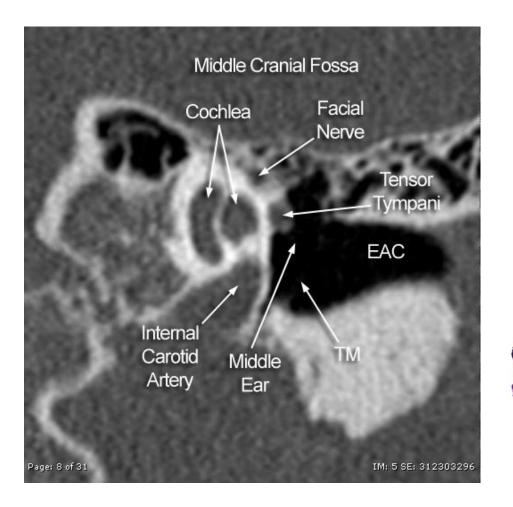

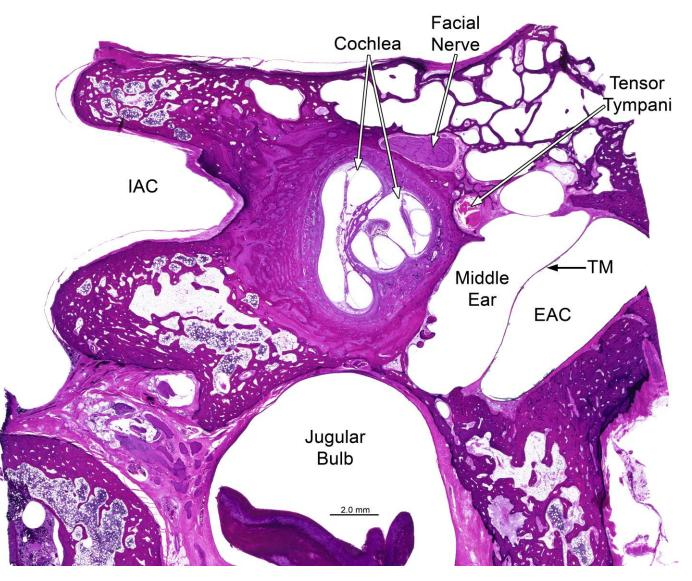

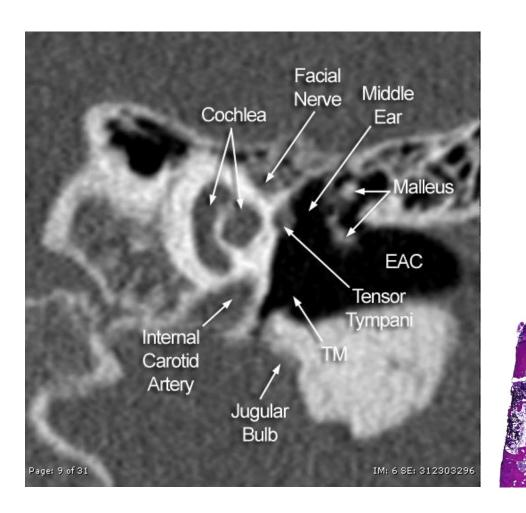

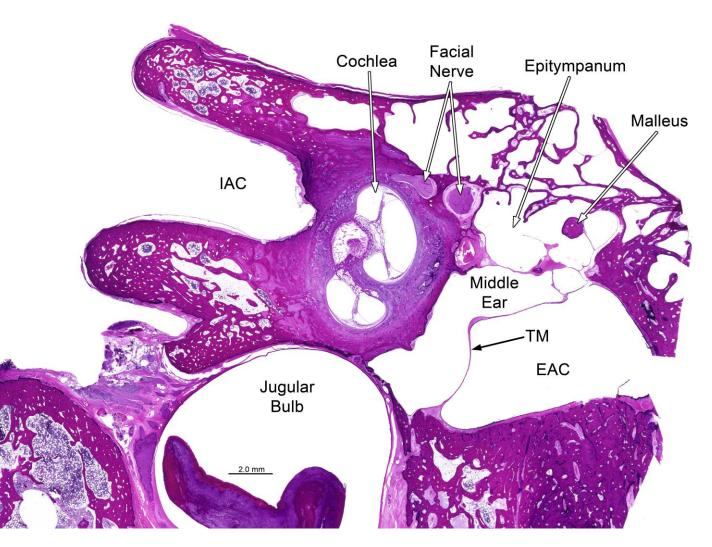

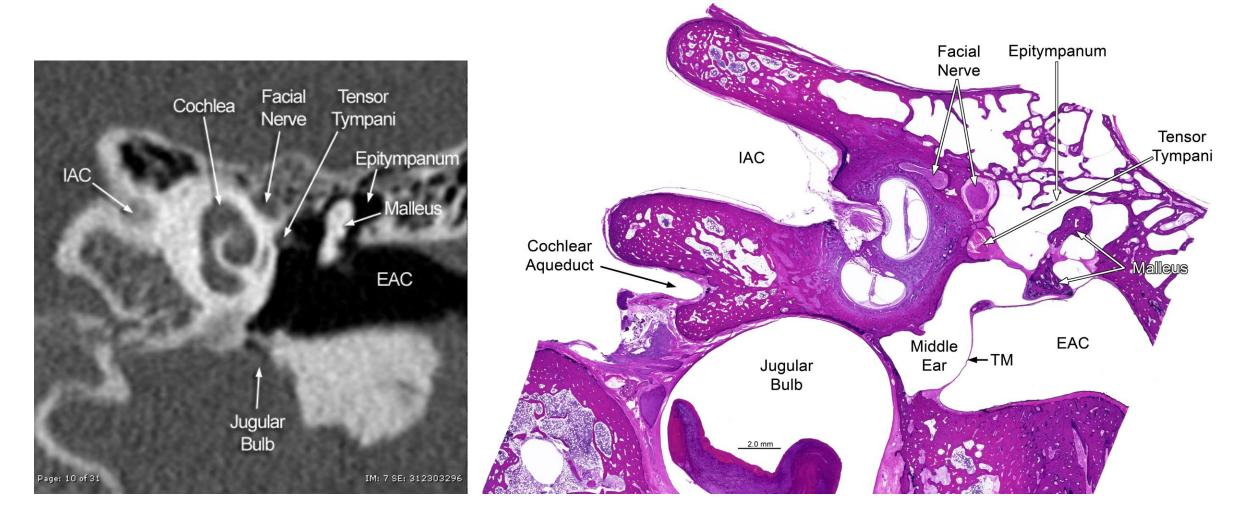

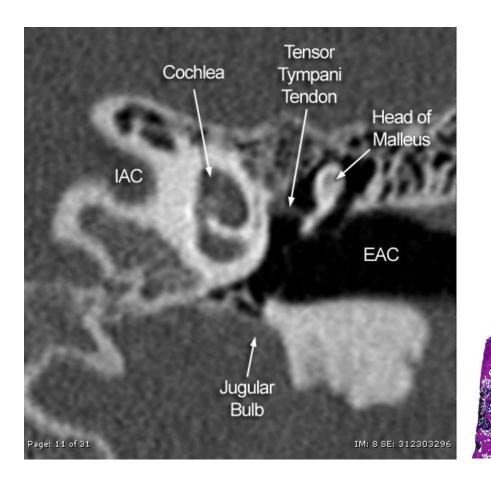

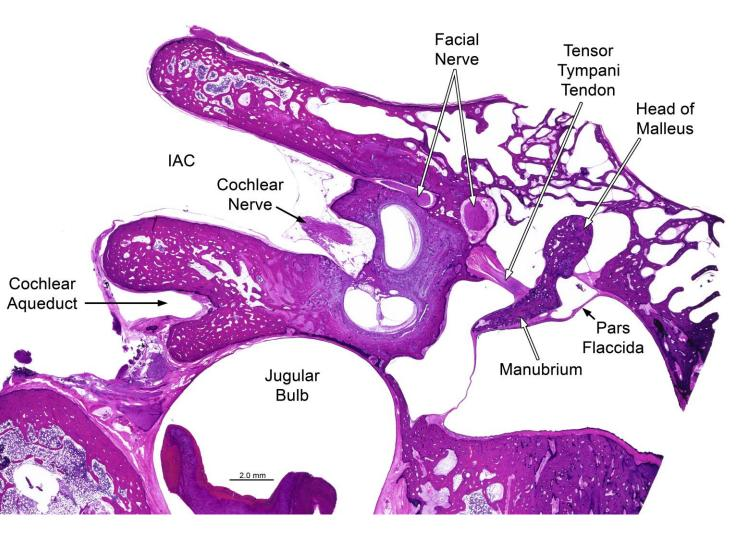

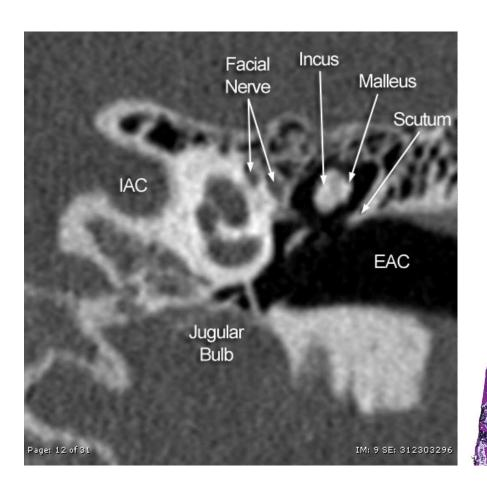

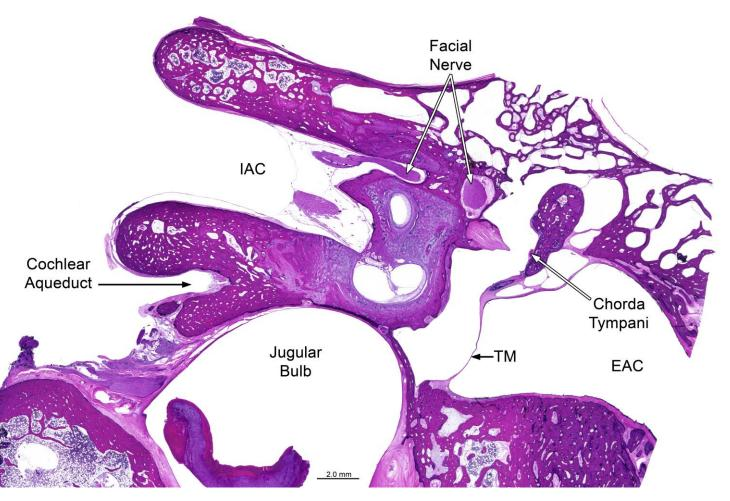

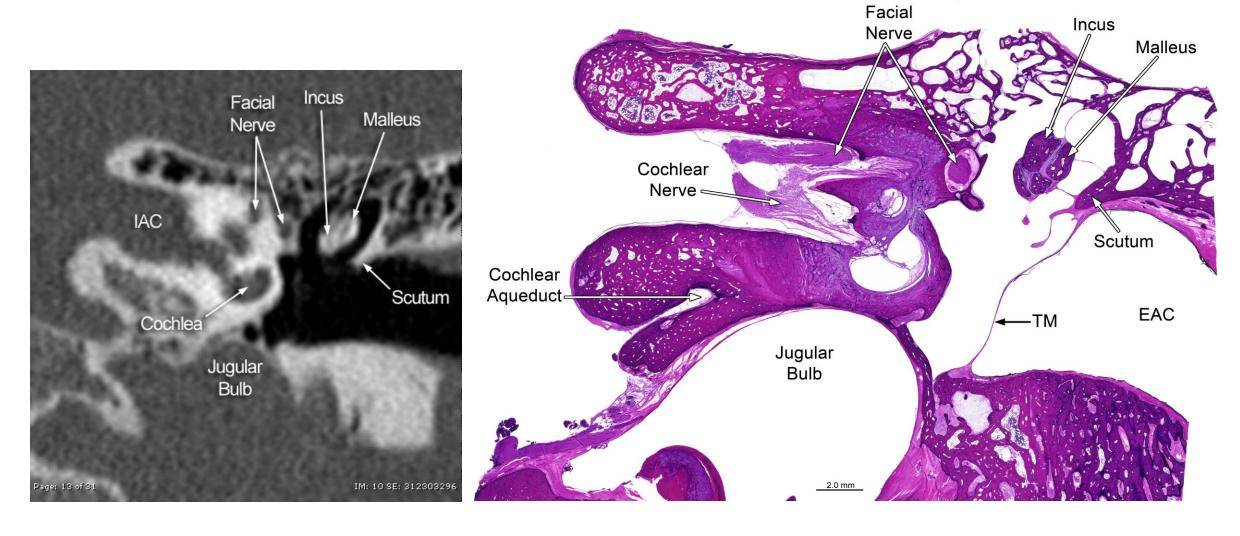

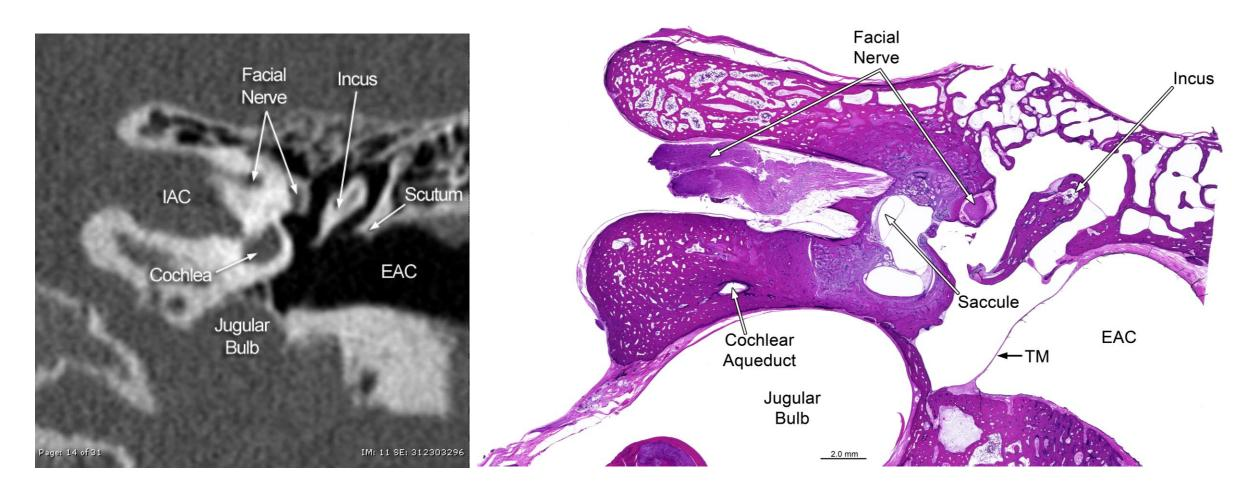

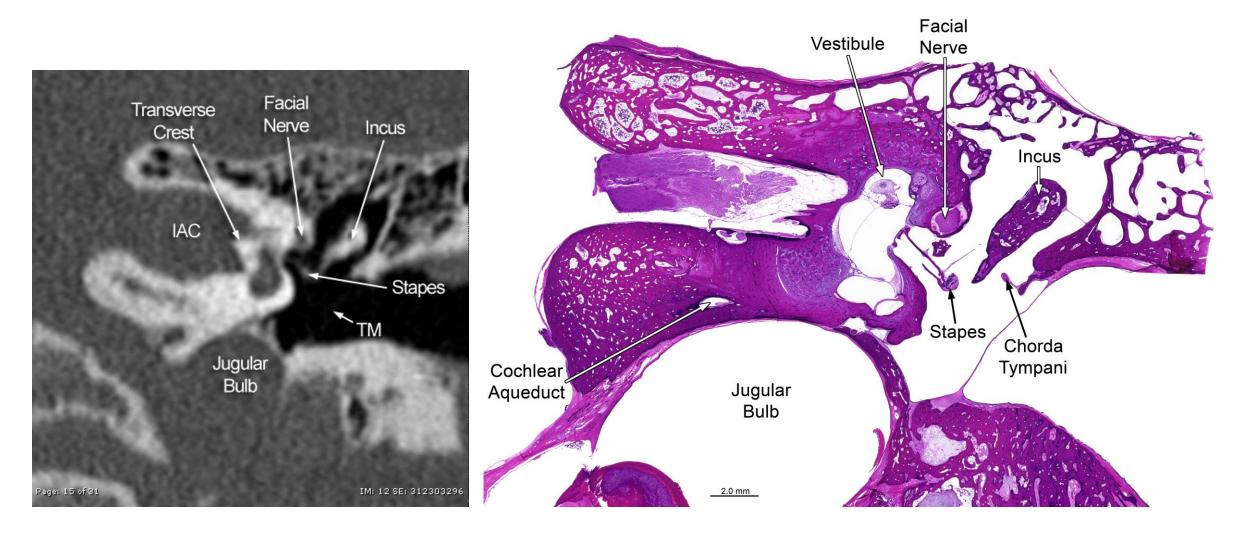

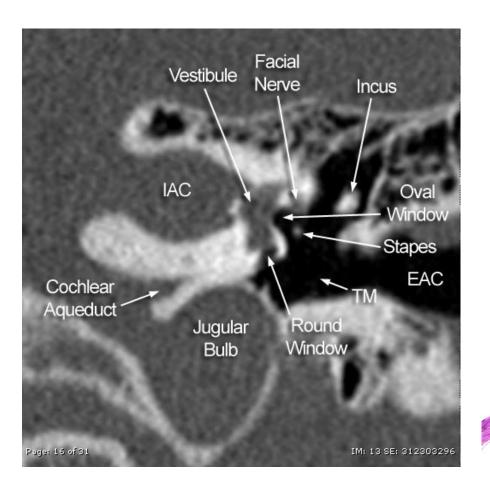

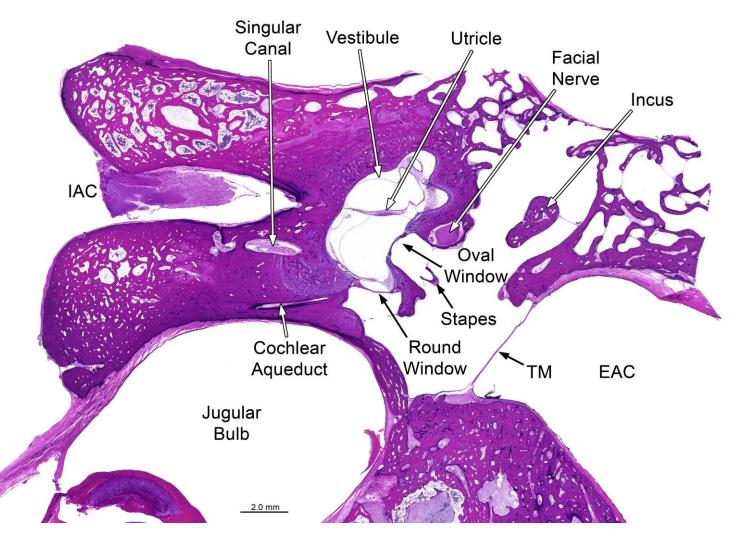

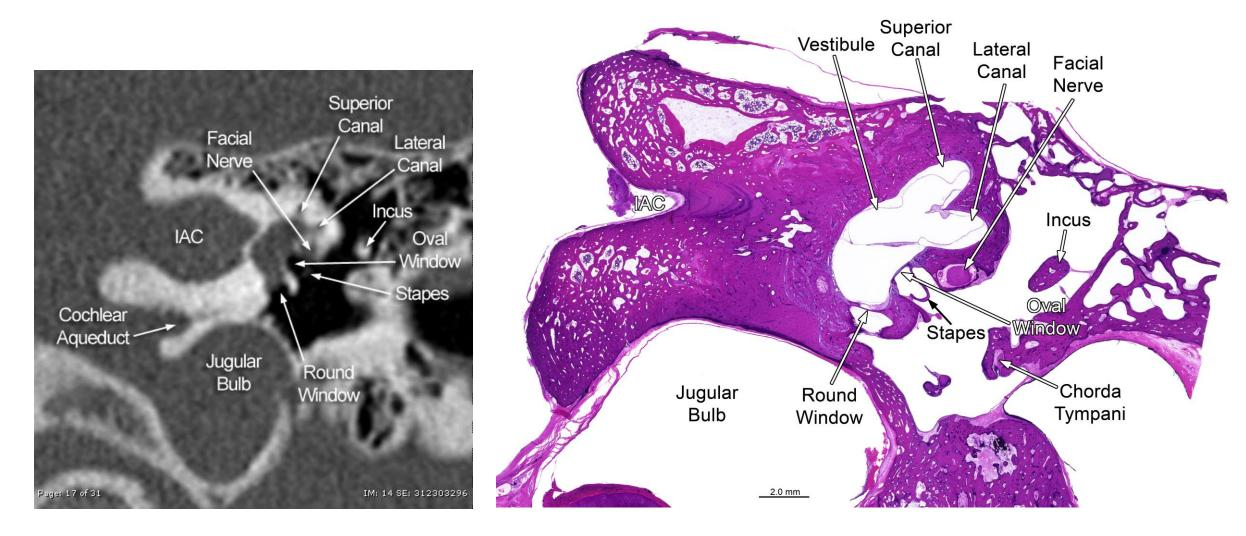

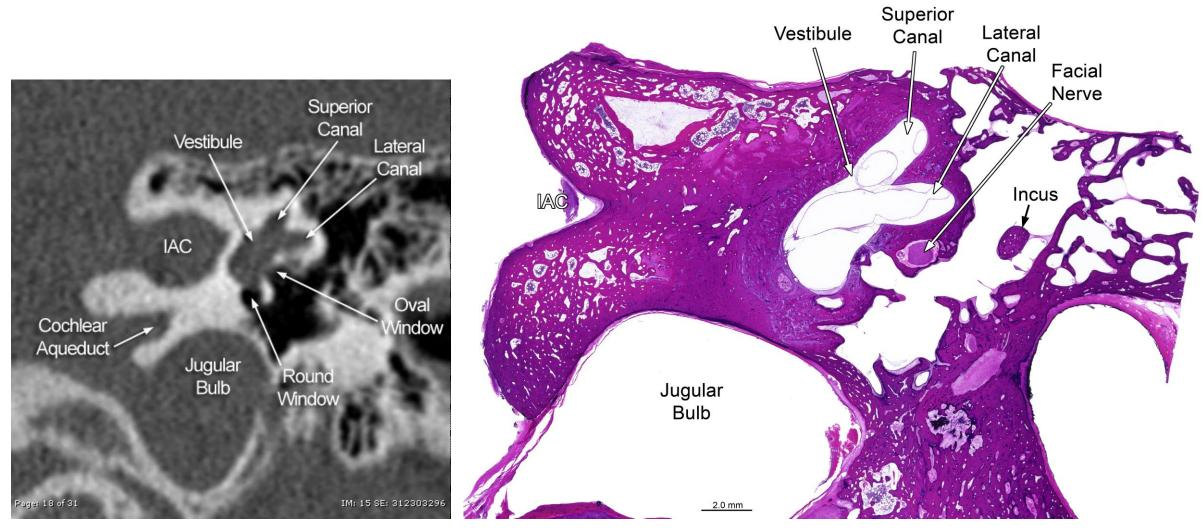

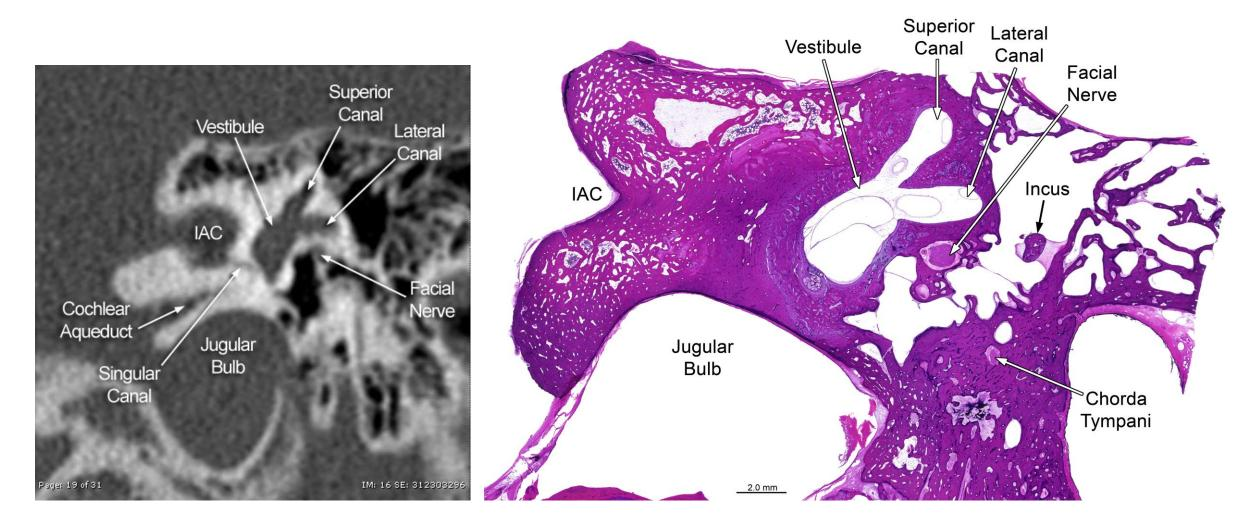

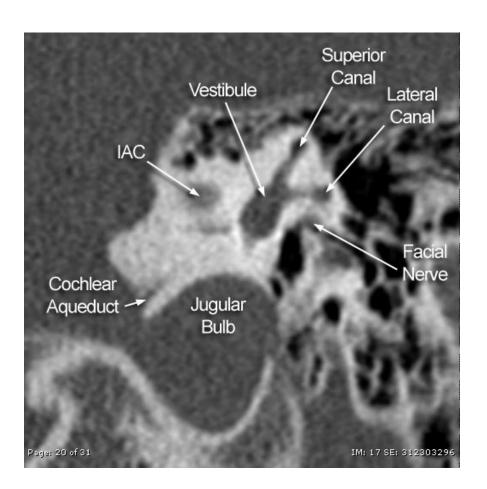

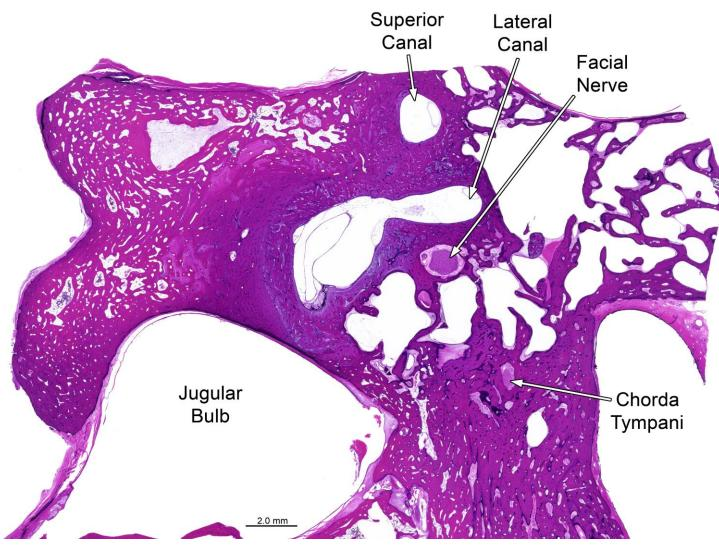

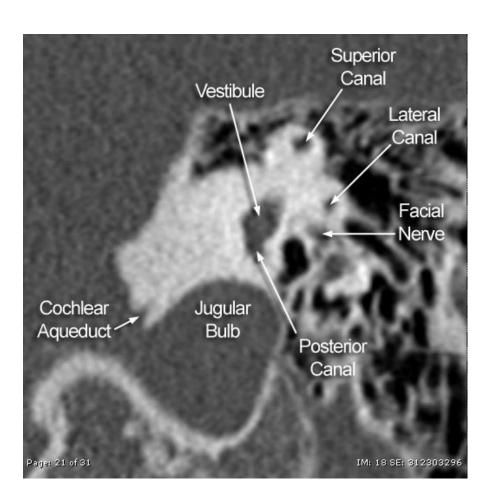

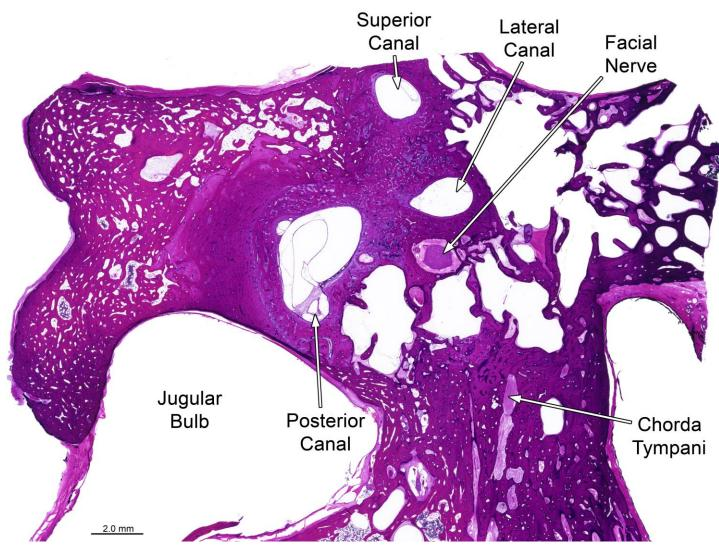

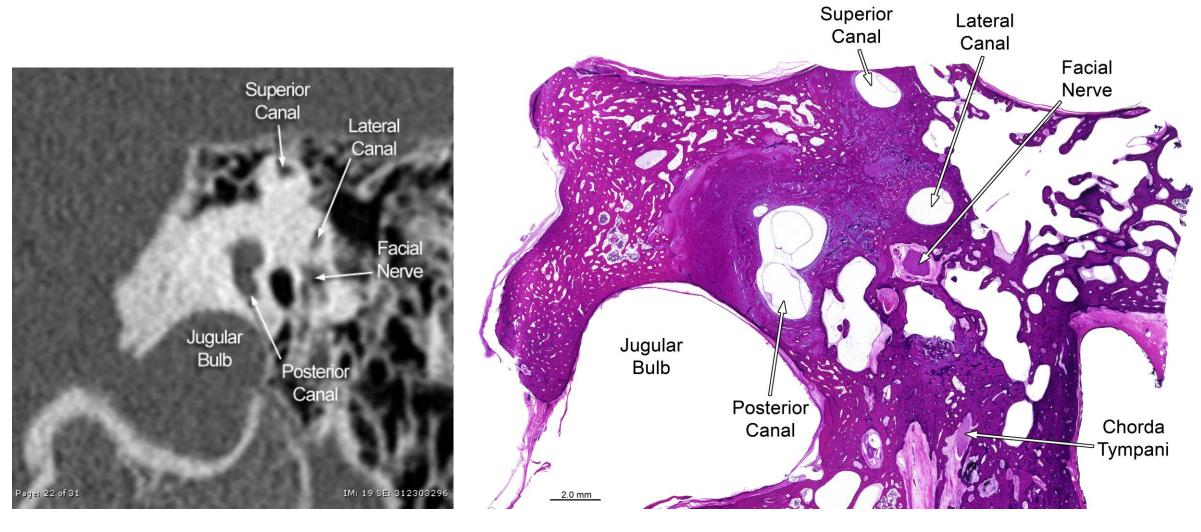

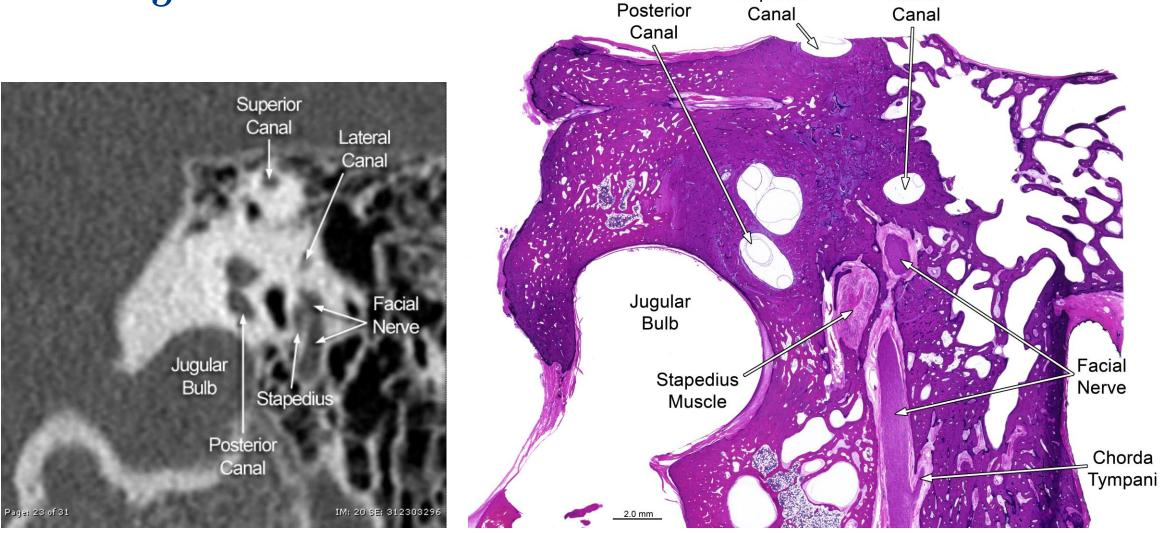

Superior

Lateral





























